Кости скелета

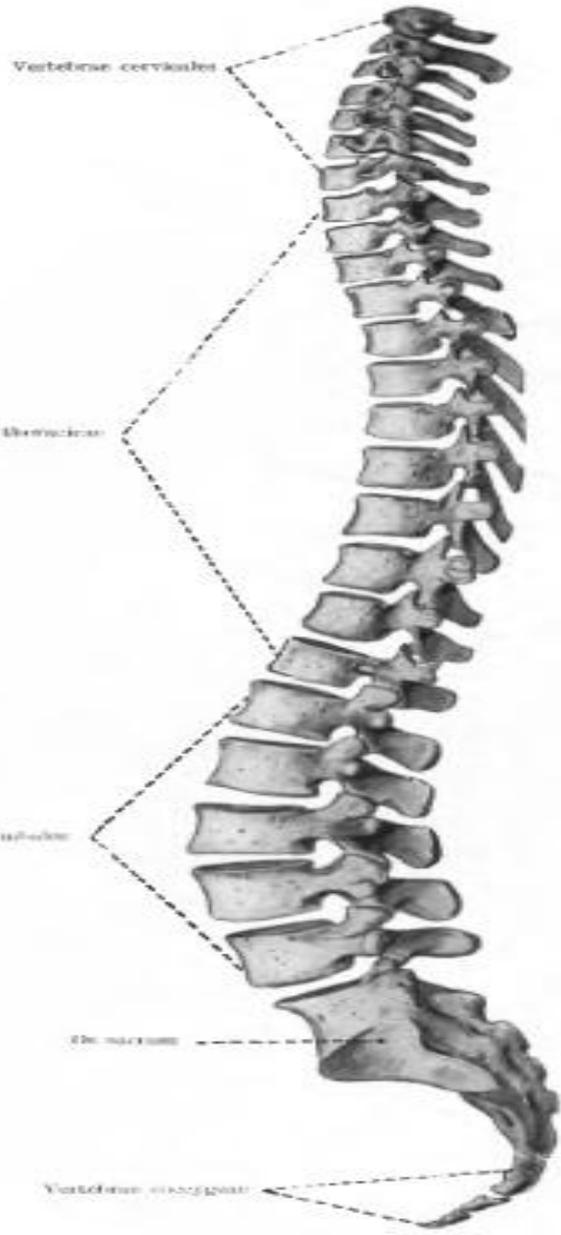

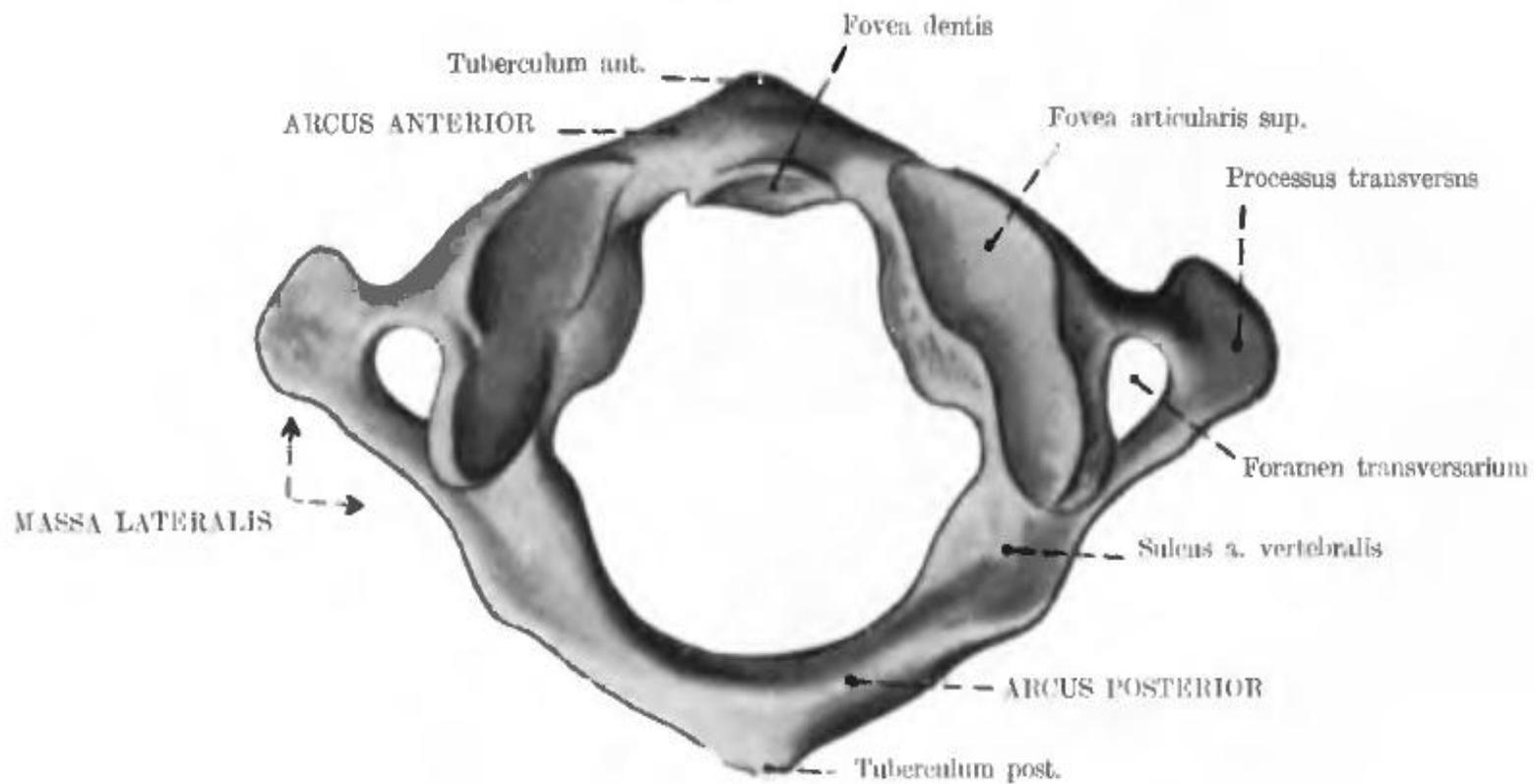

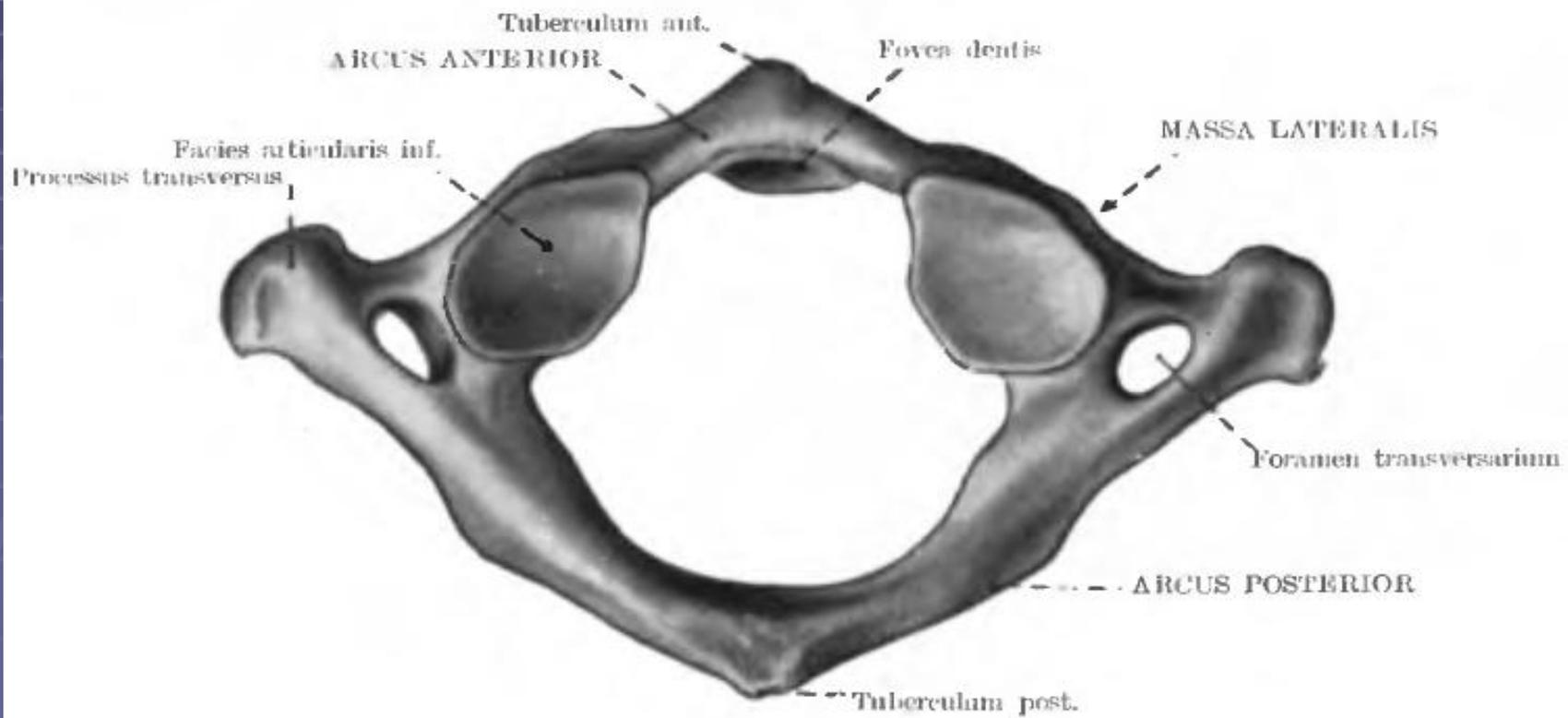

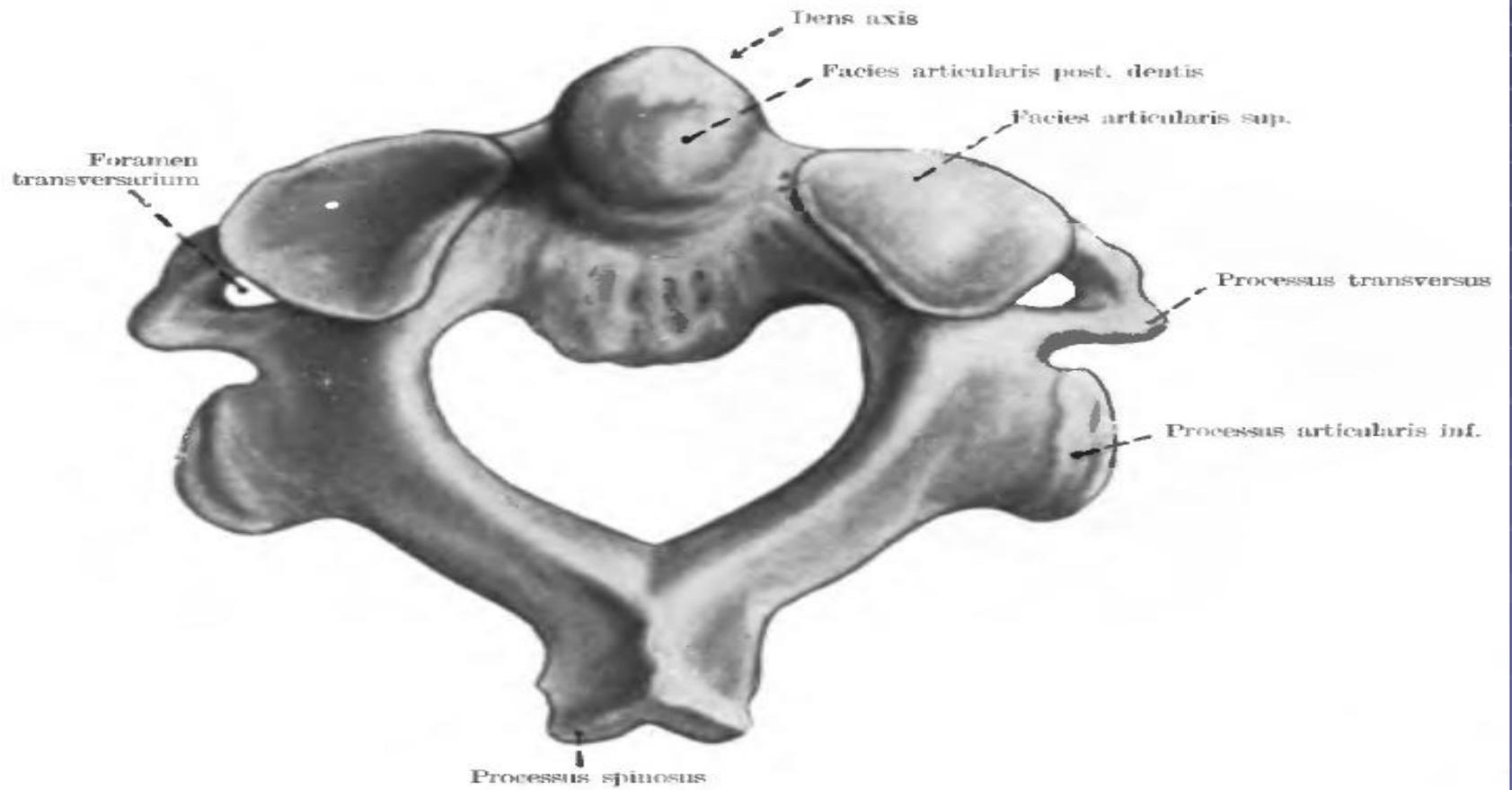

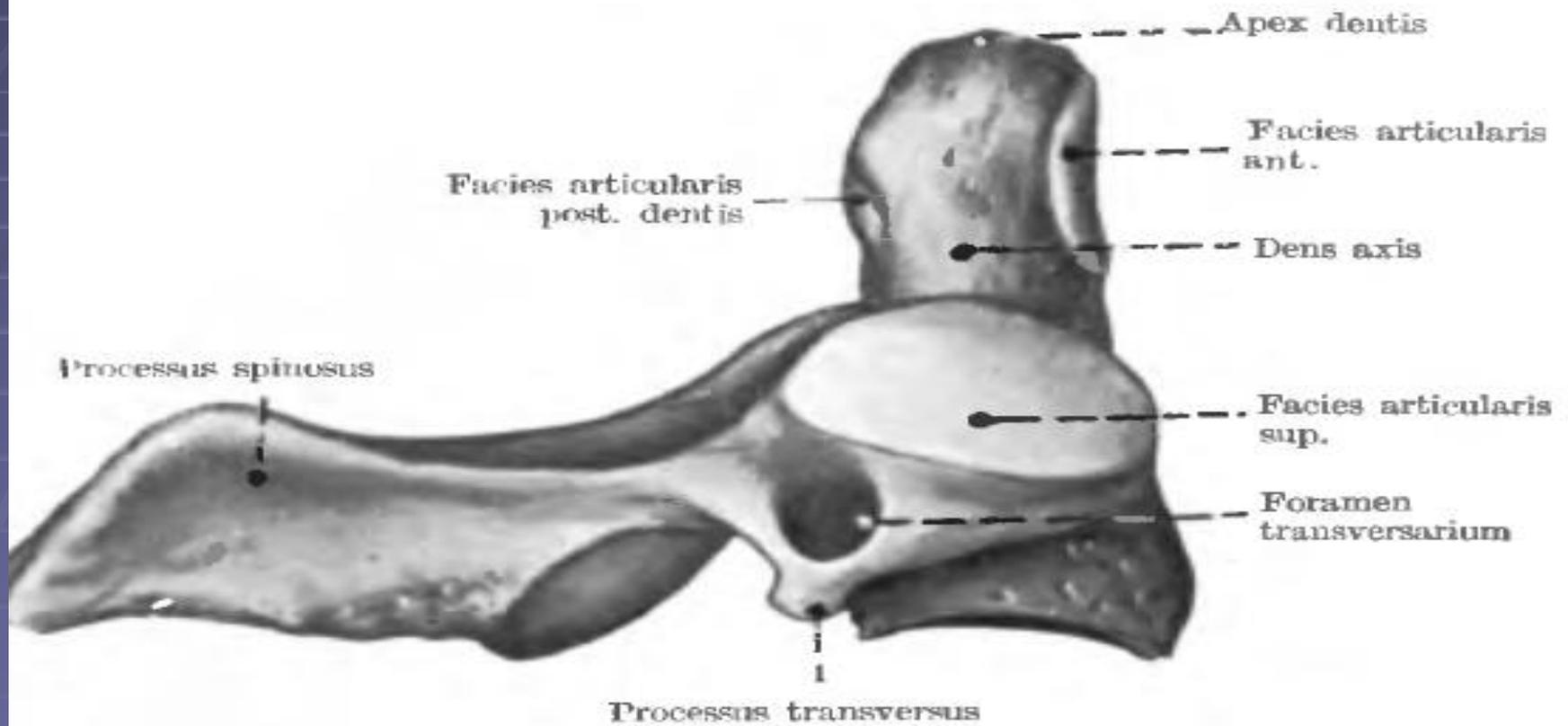

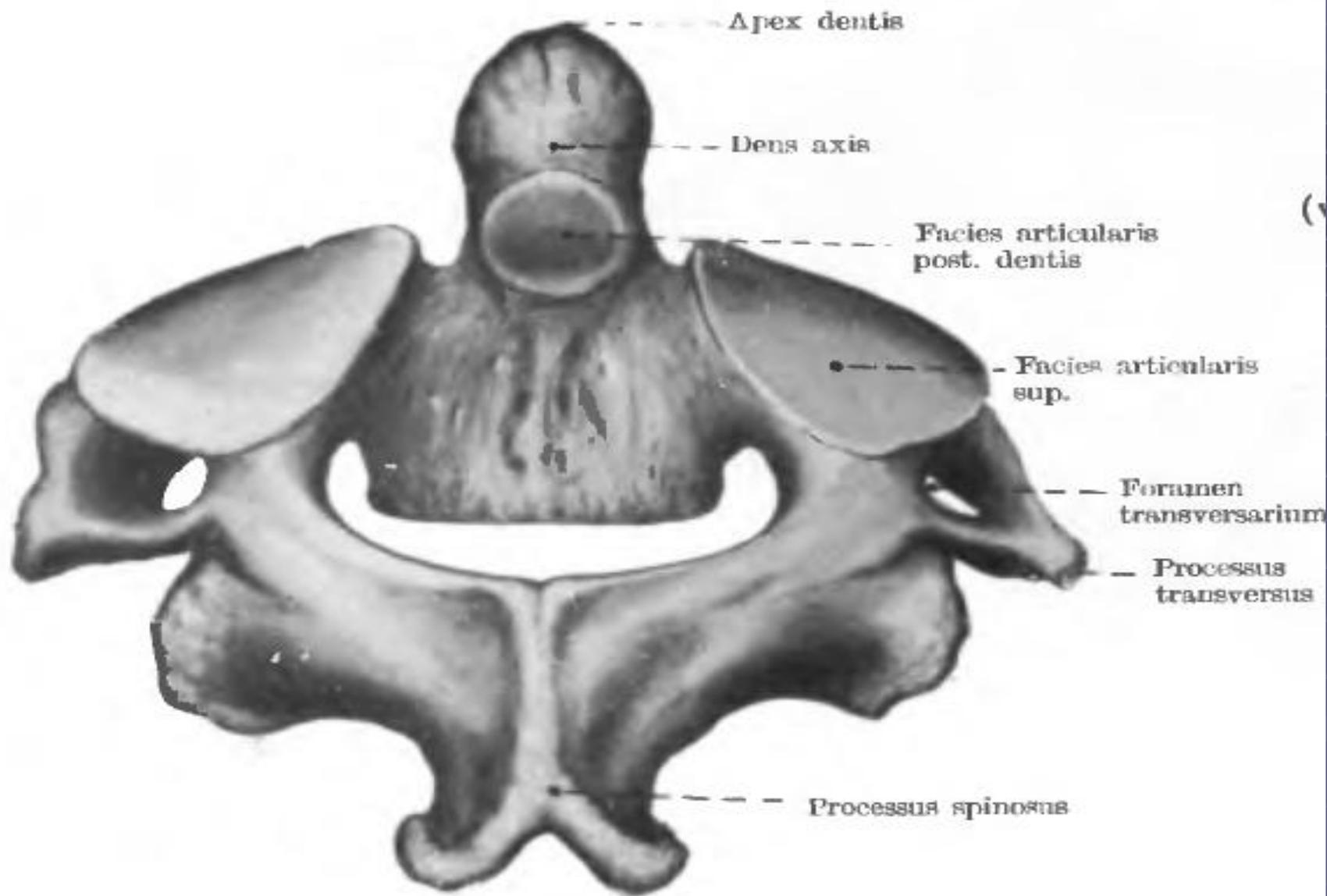

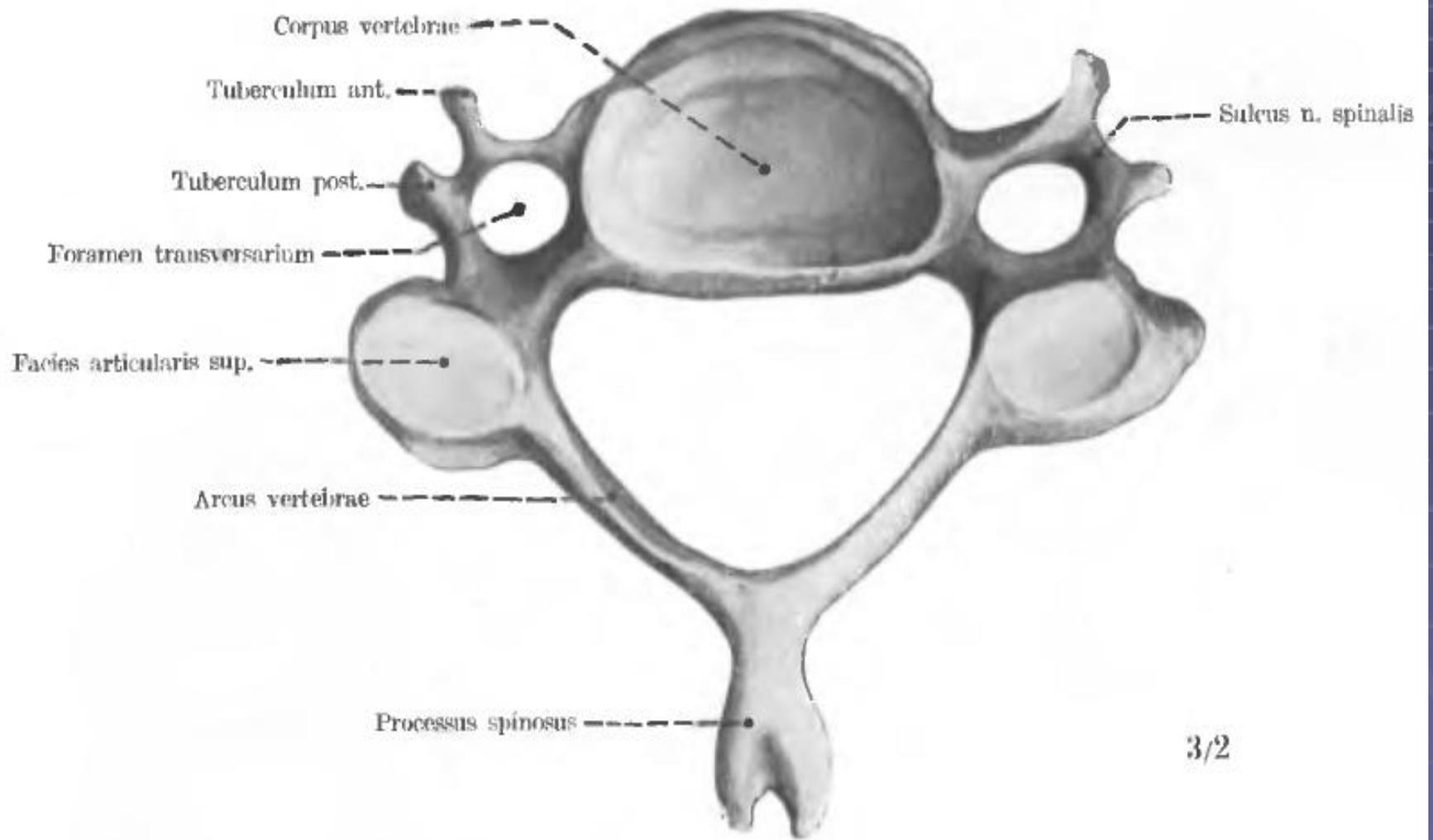

ШЕЙНЫЙ

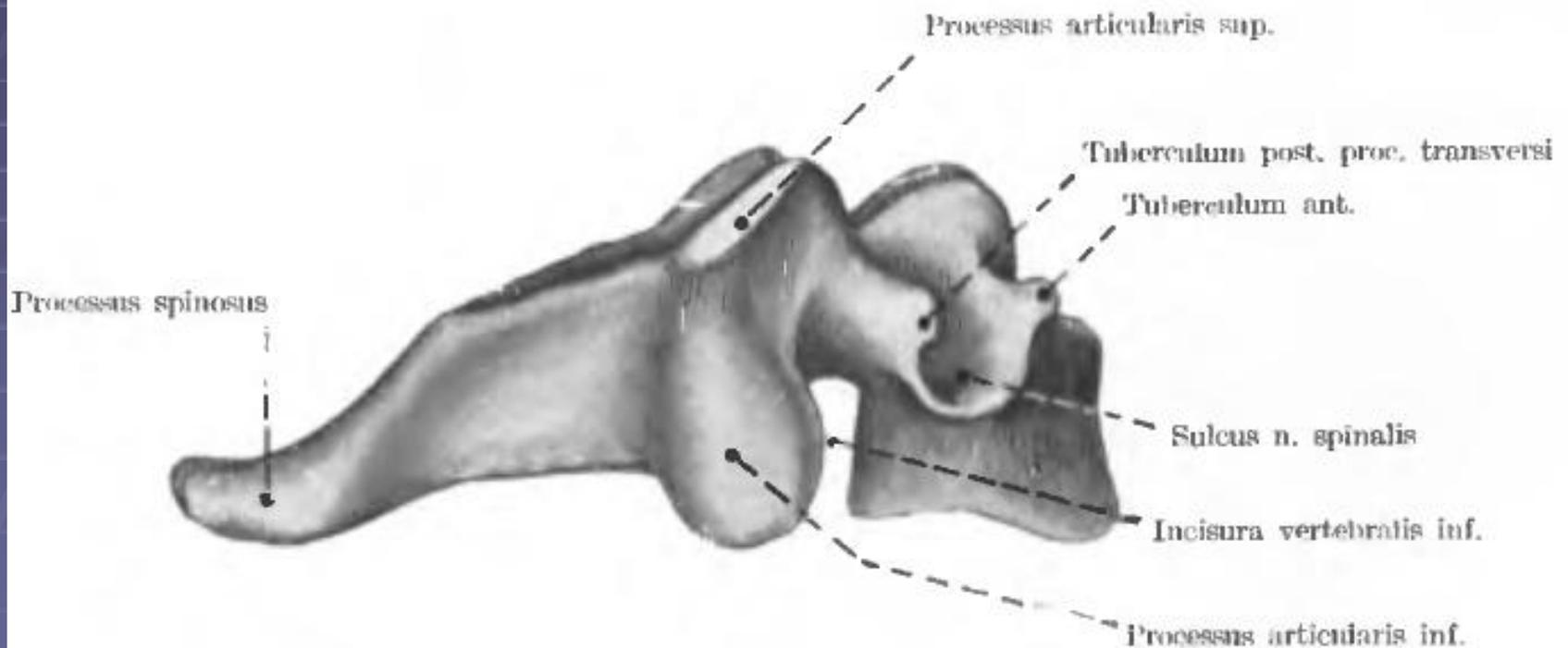

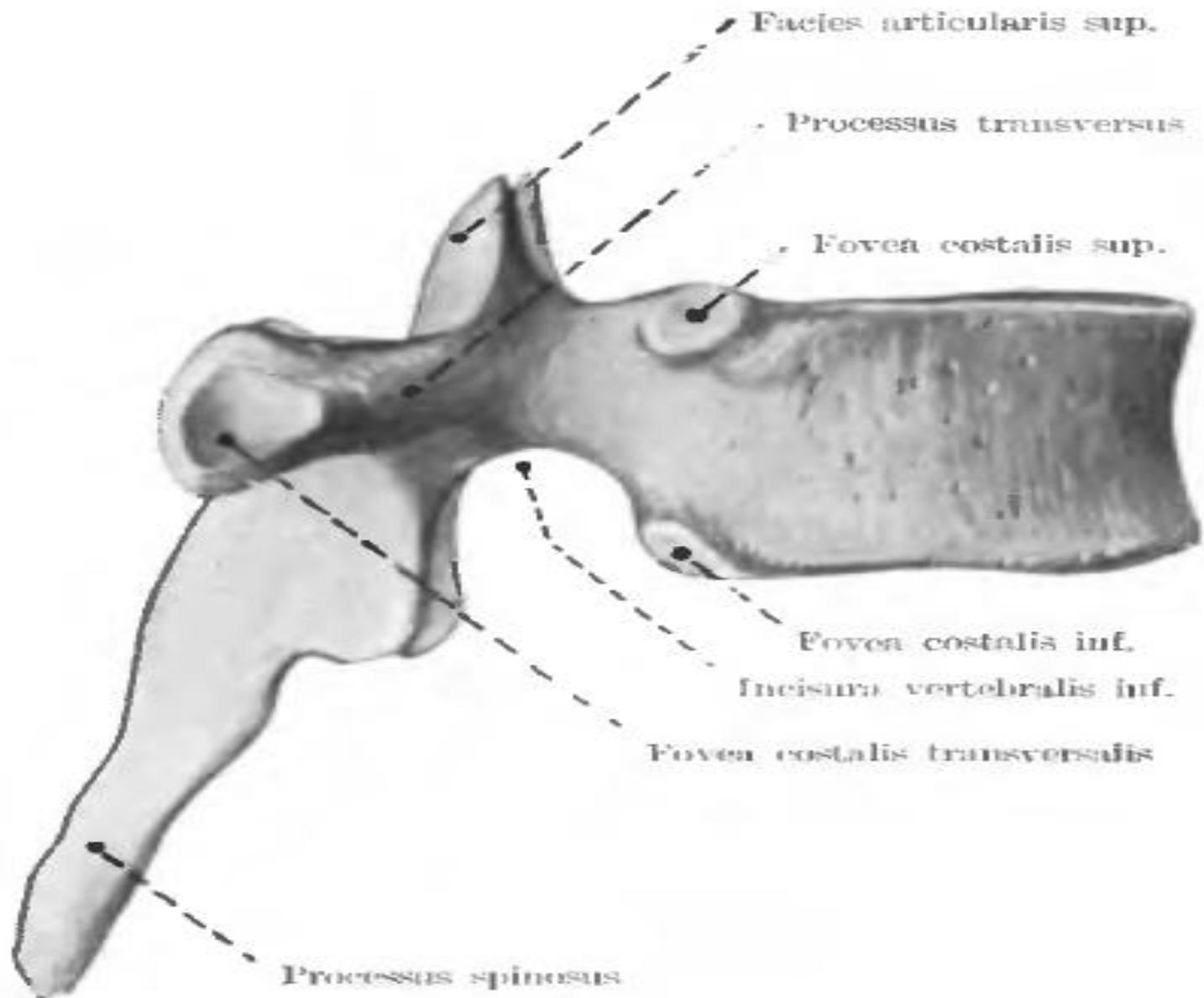

грудной



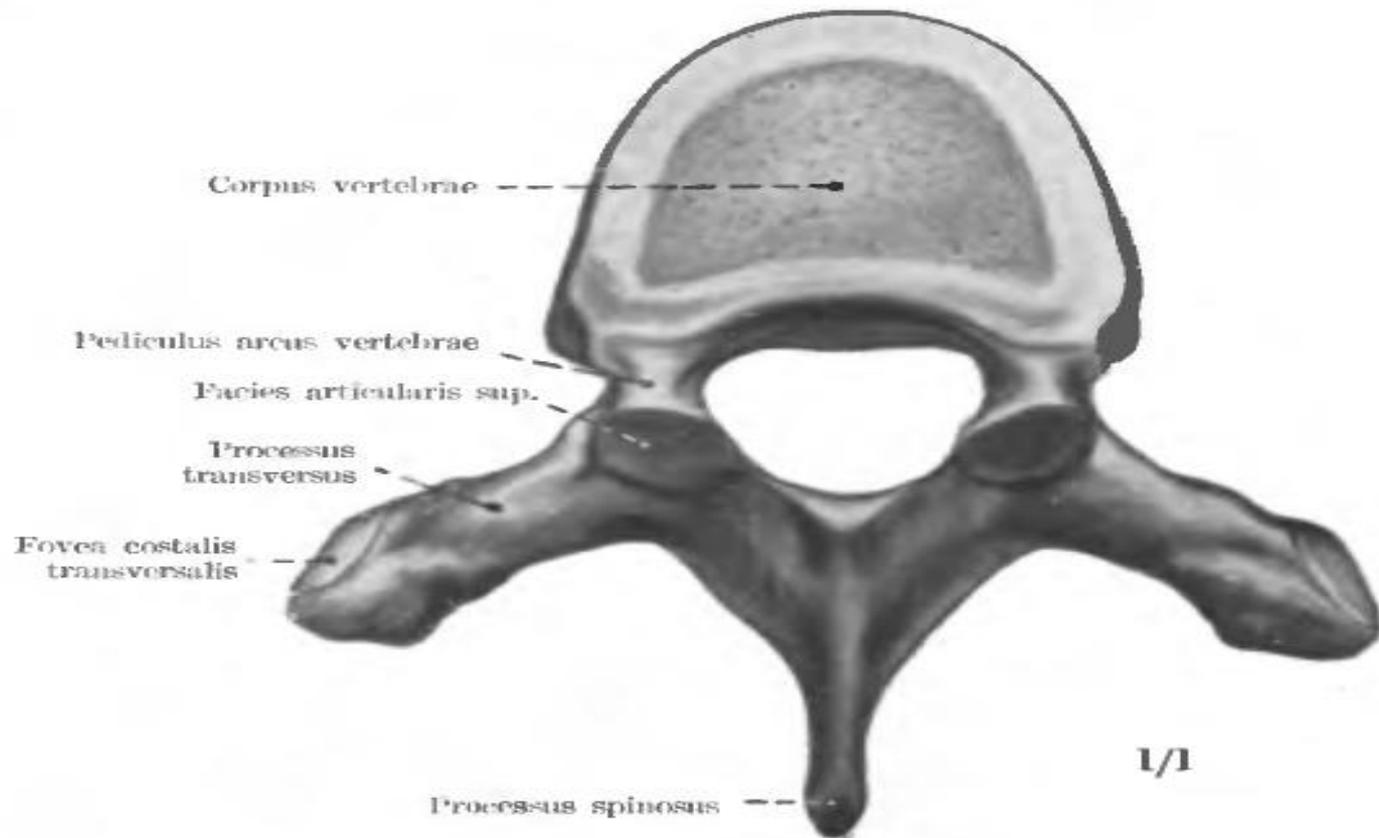

грудной



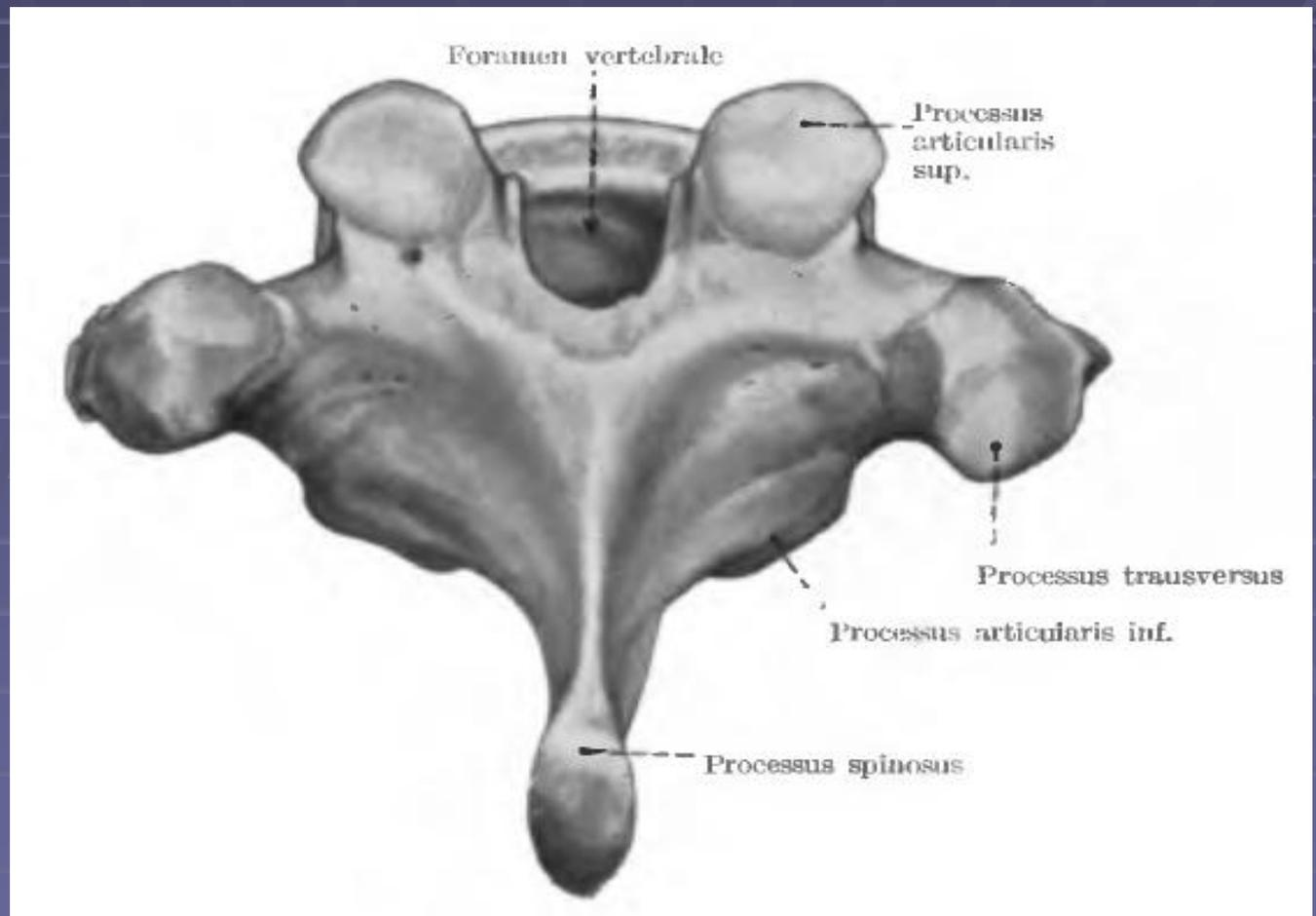

ПОЯСНИЧНЫЙ

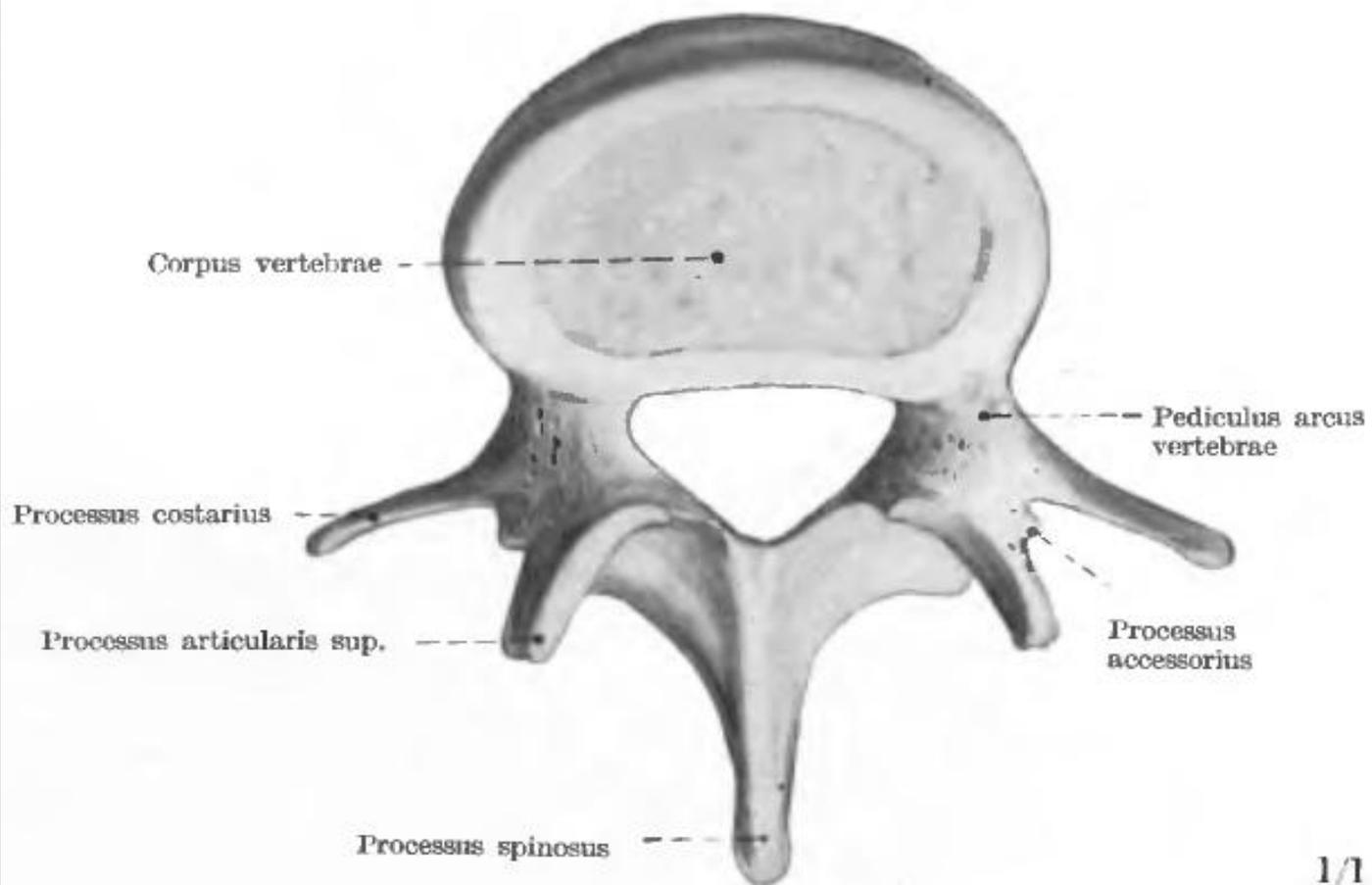

ПОЯСНИЧНЫЙ

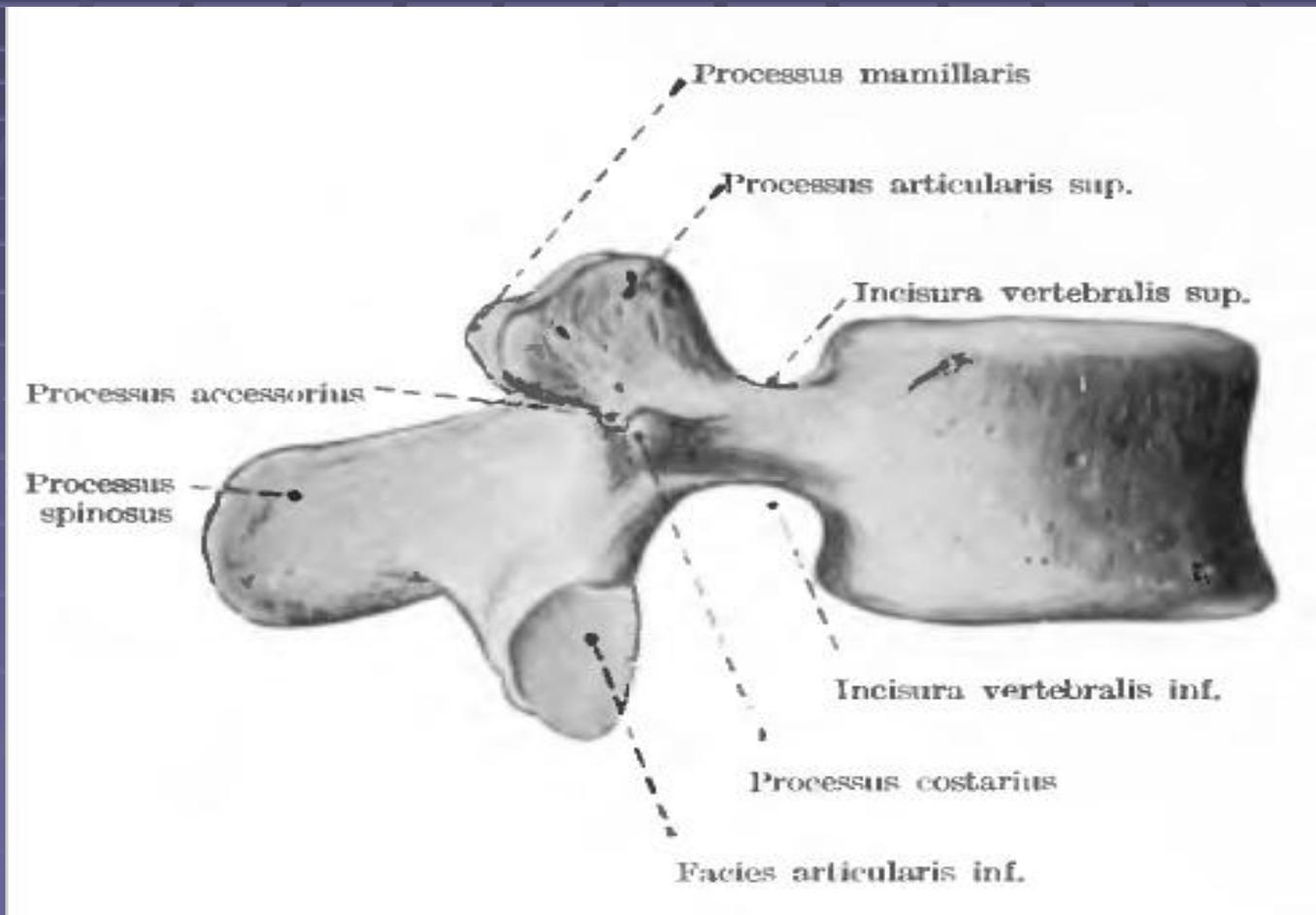

ПОЯСНИЧНЫЙ

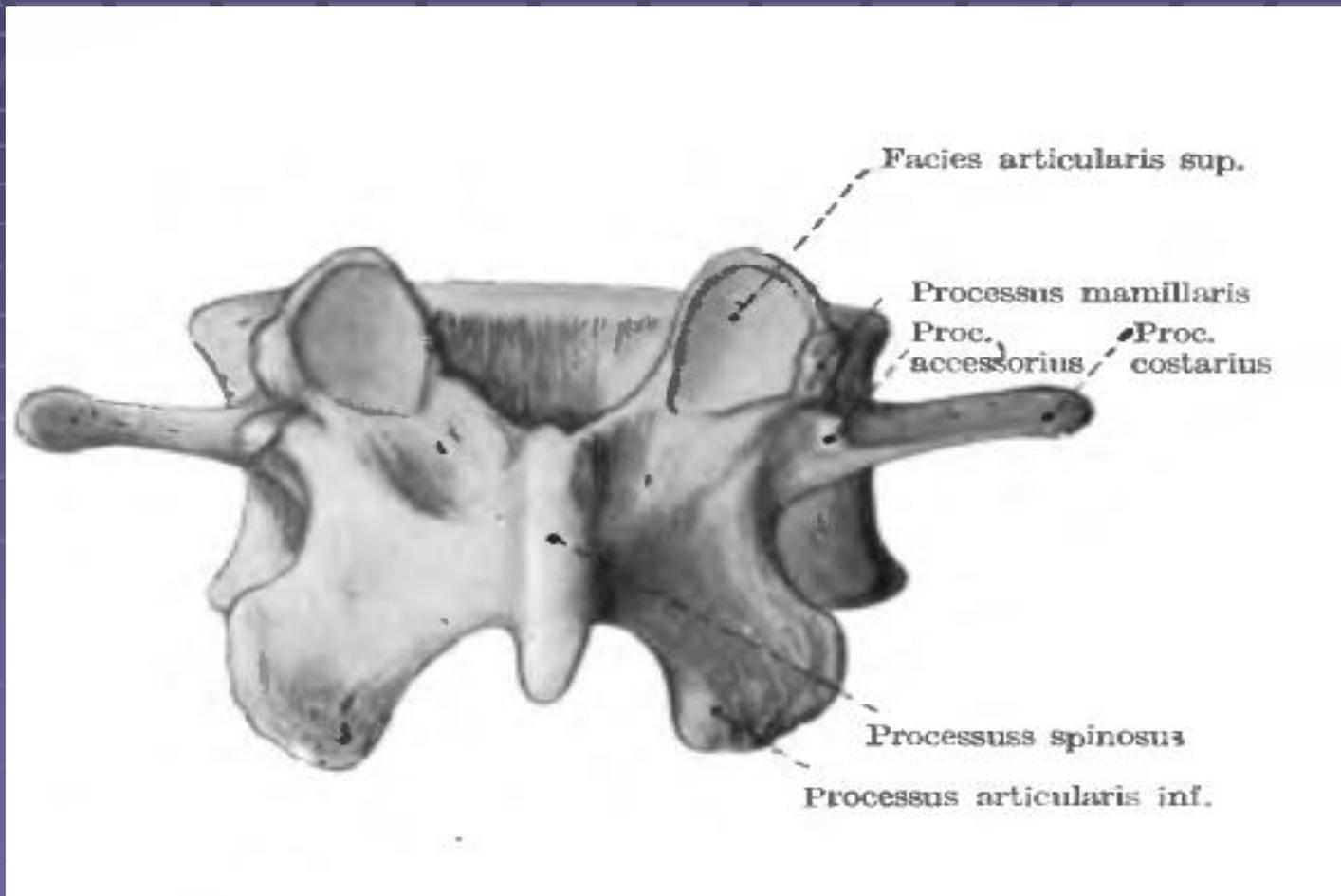

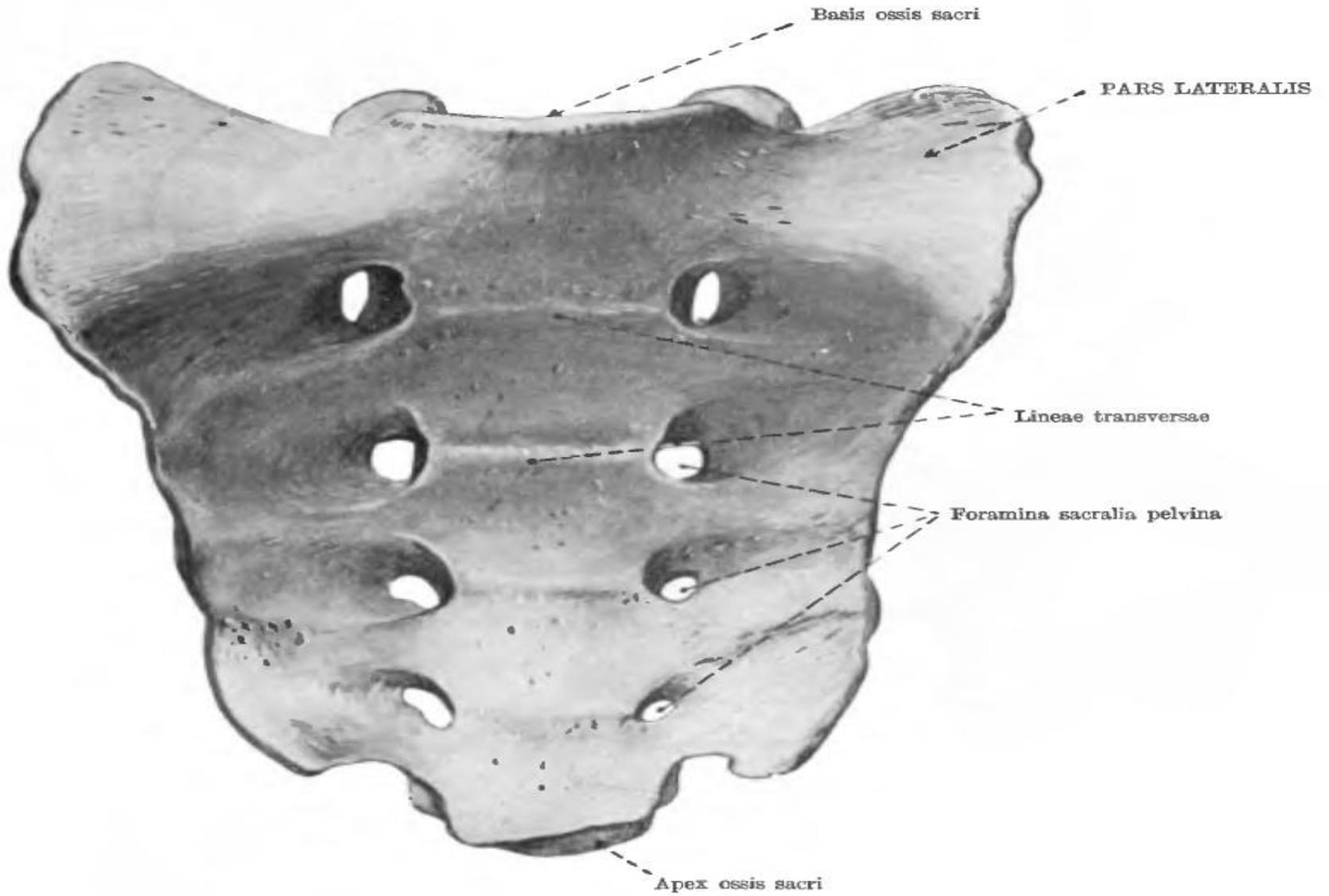

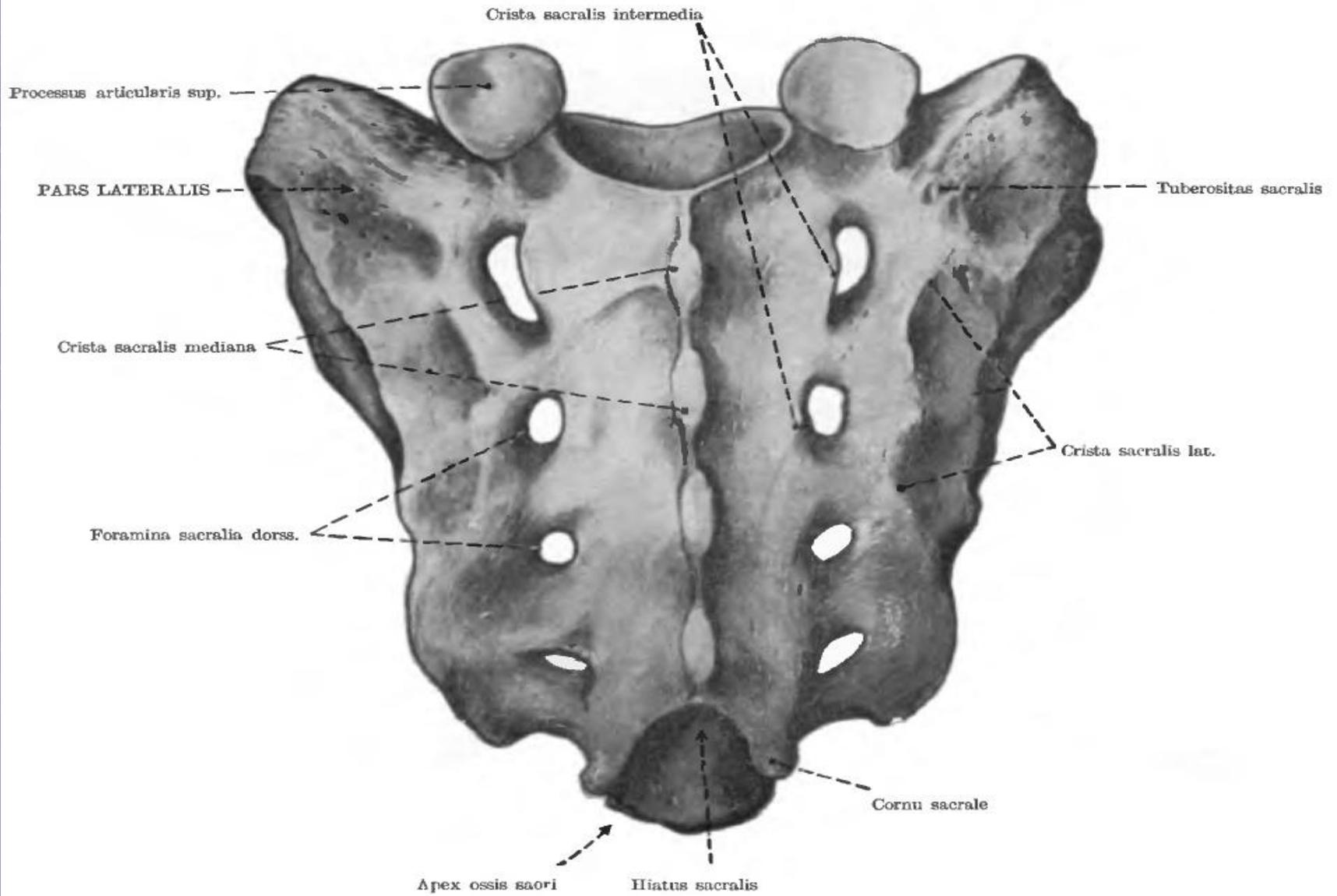

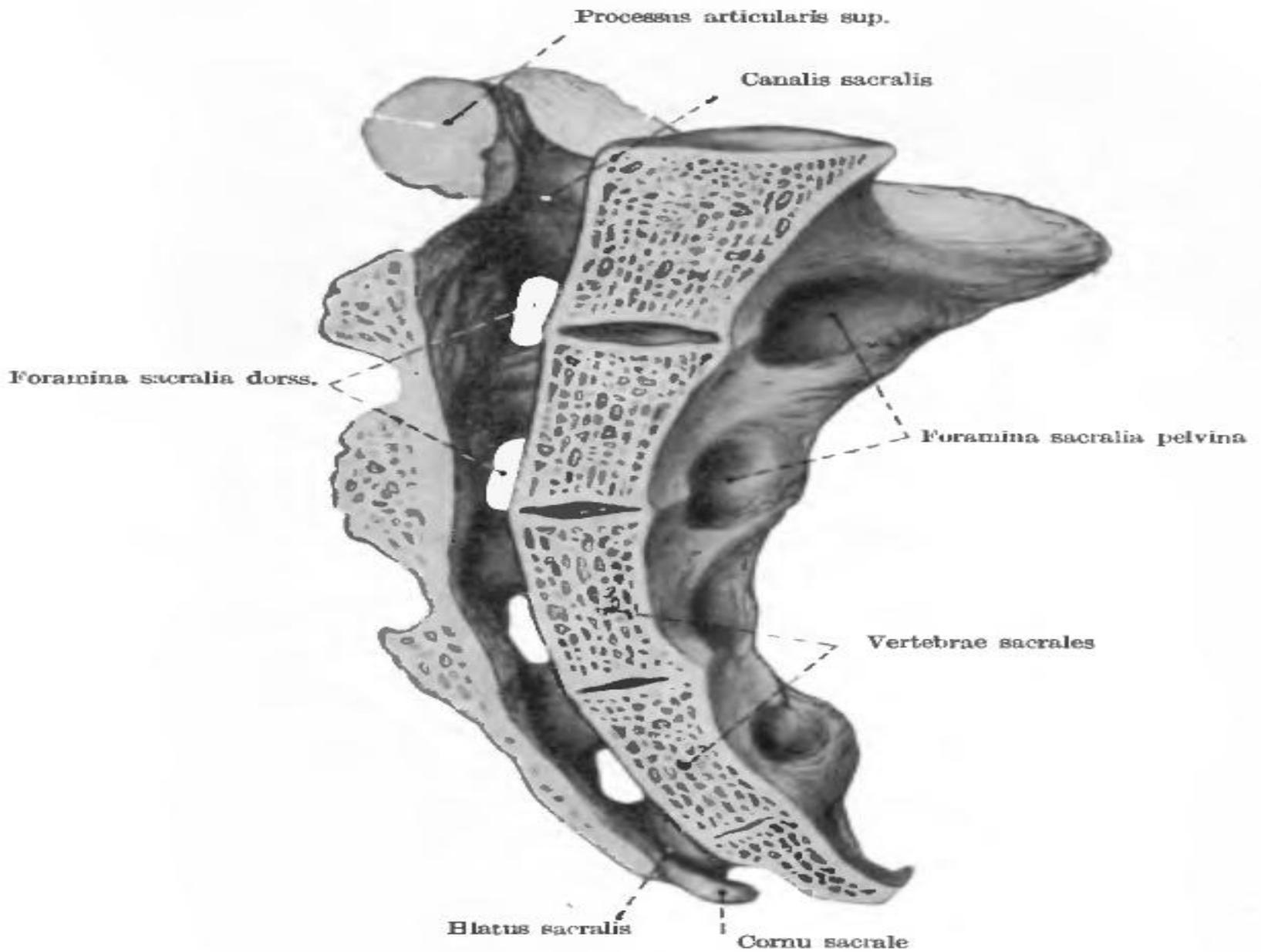

КОПЧИКОВАЯ







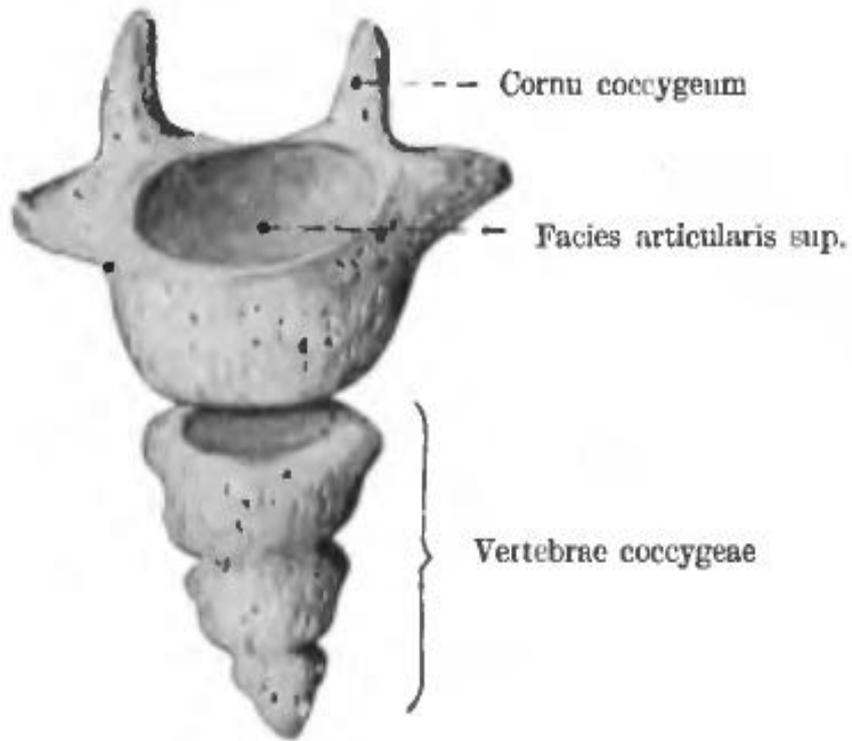

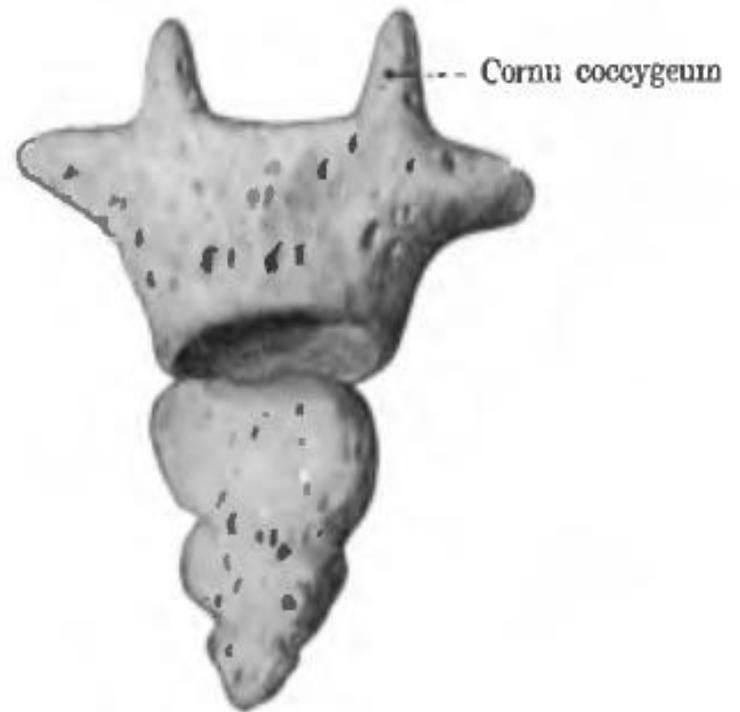

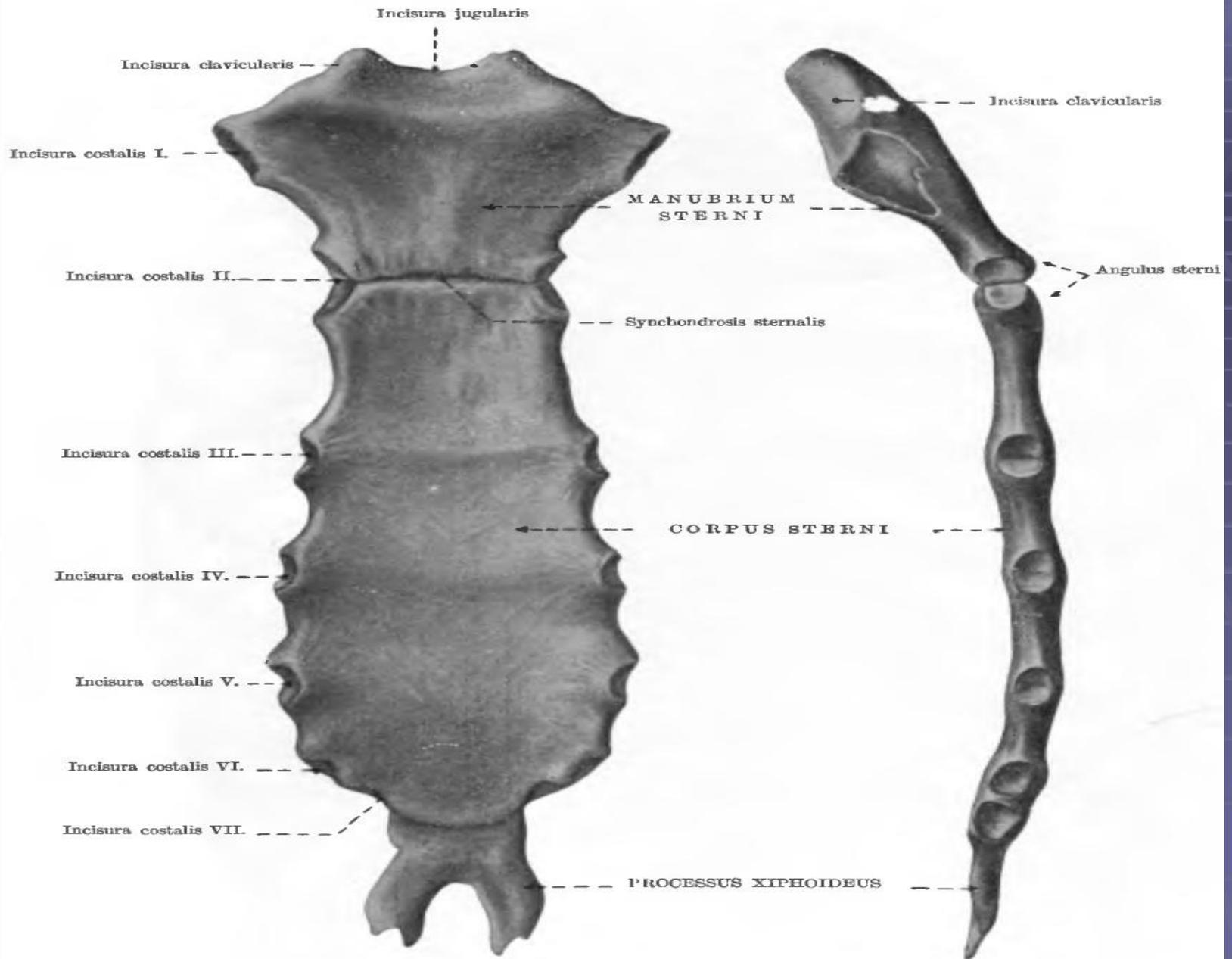

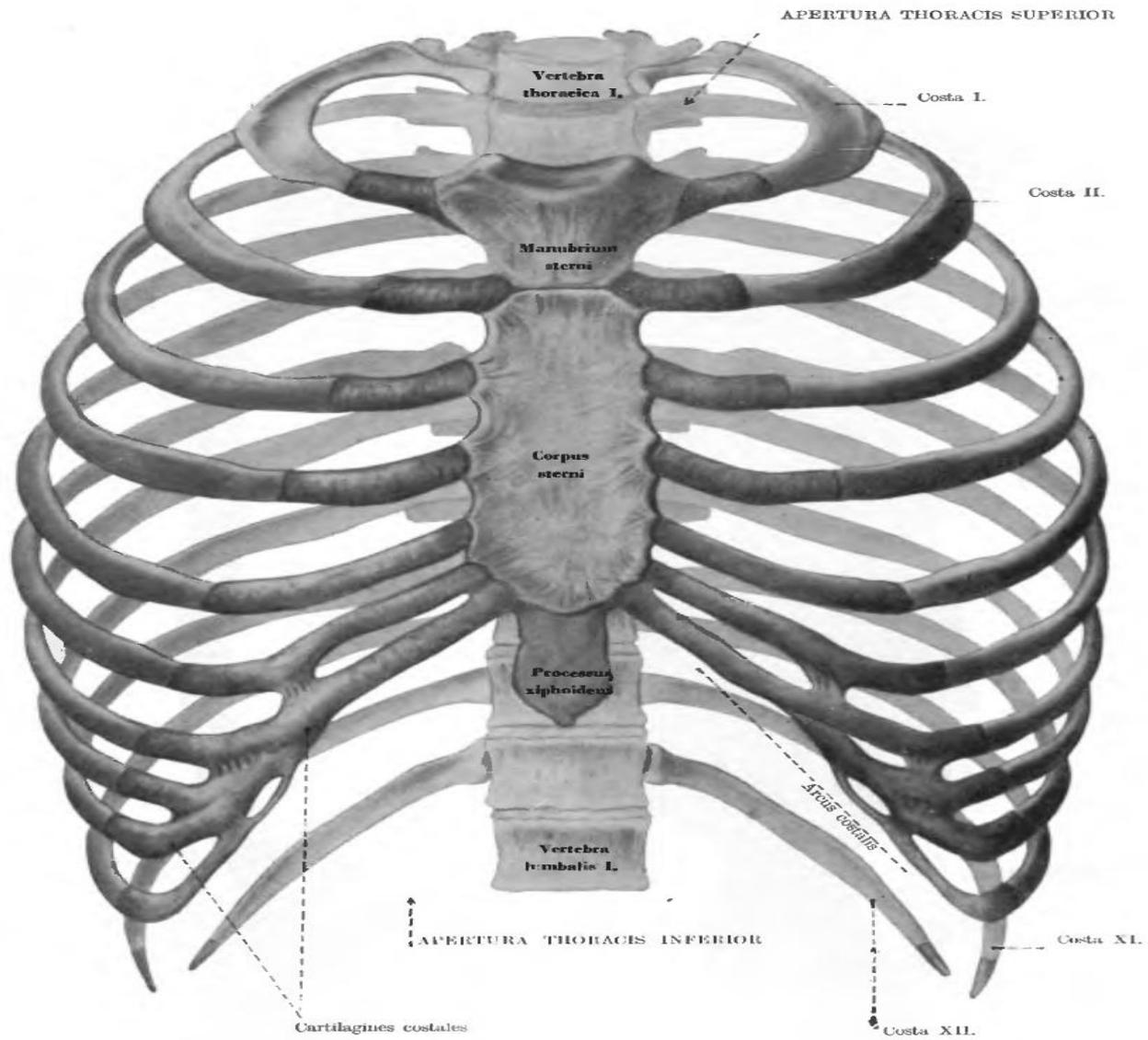

Vertebra thoracica I.

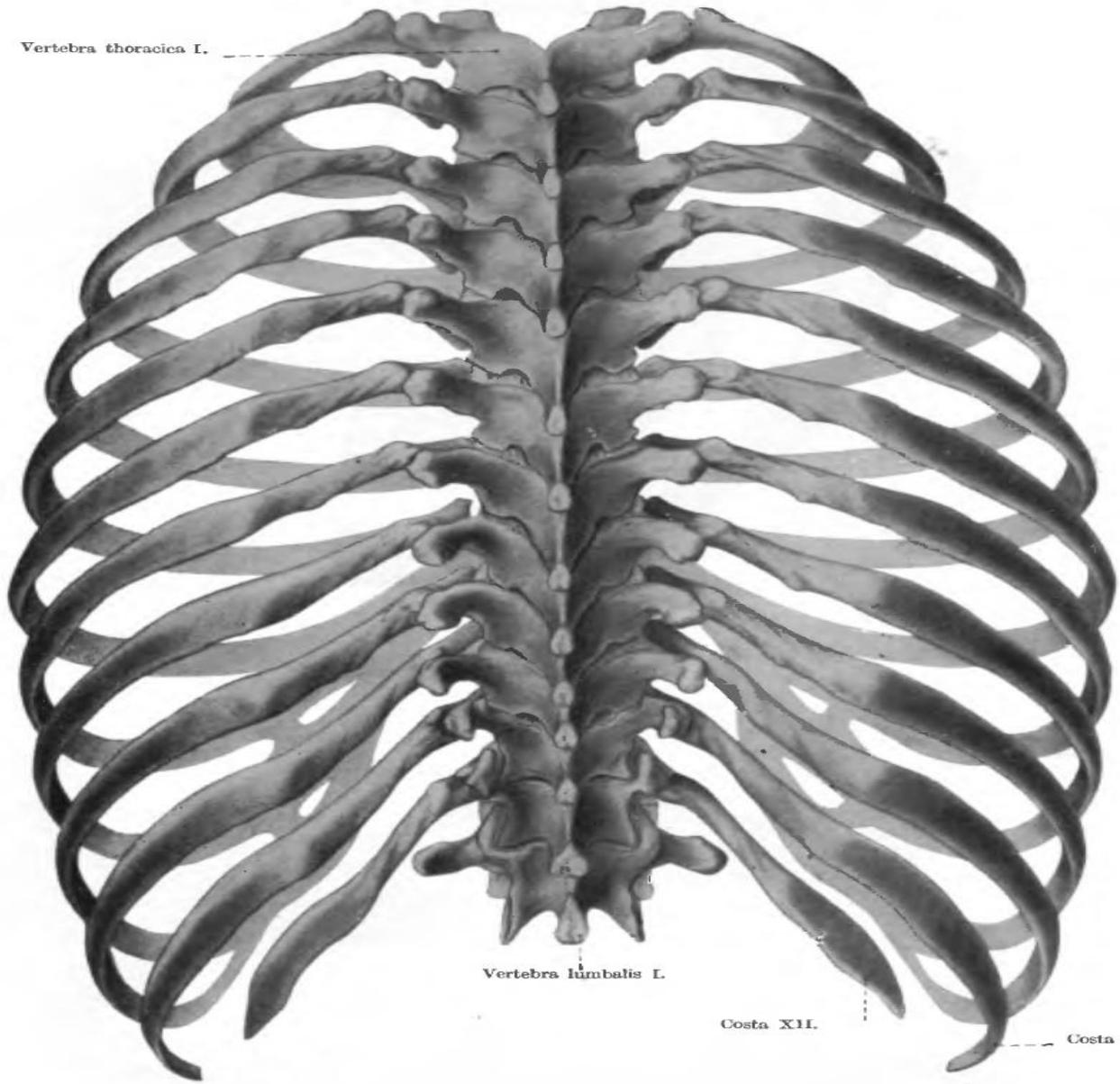

Vertebra lumbalis I.

Costa XII.

Costa XI.

1 2 ребро



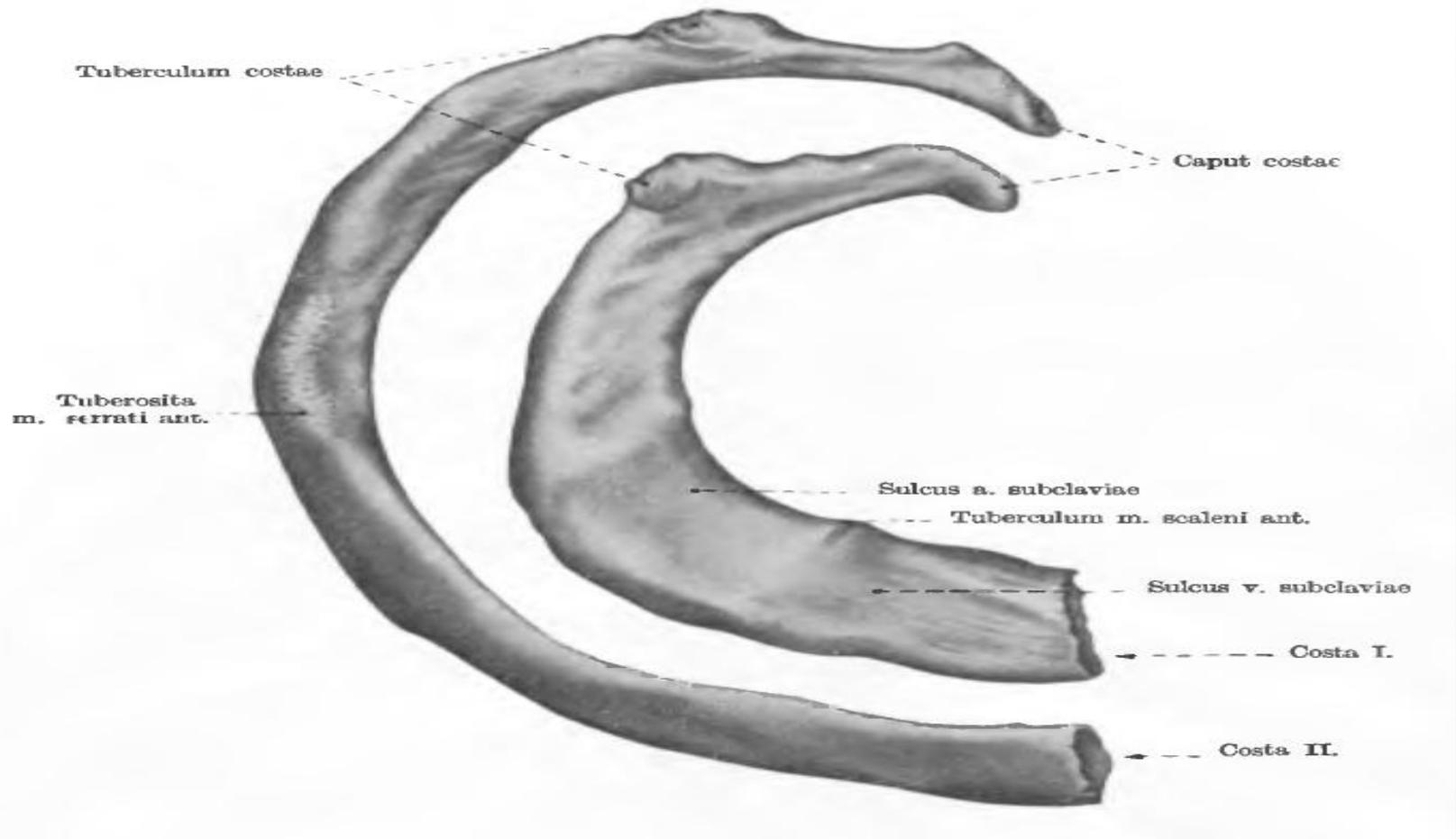

Ребро 5

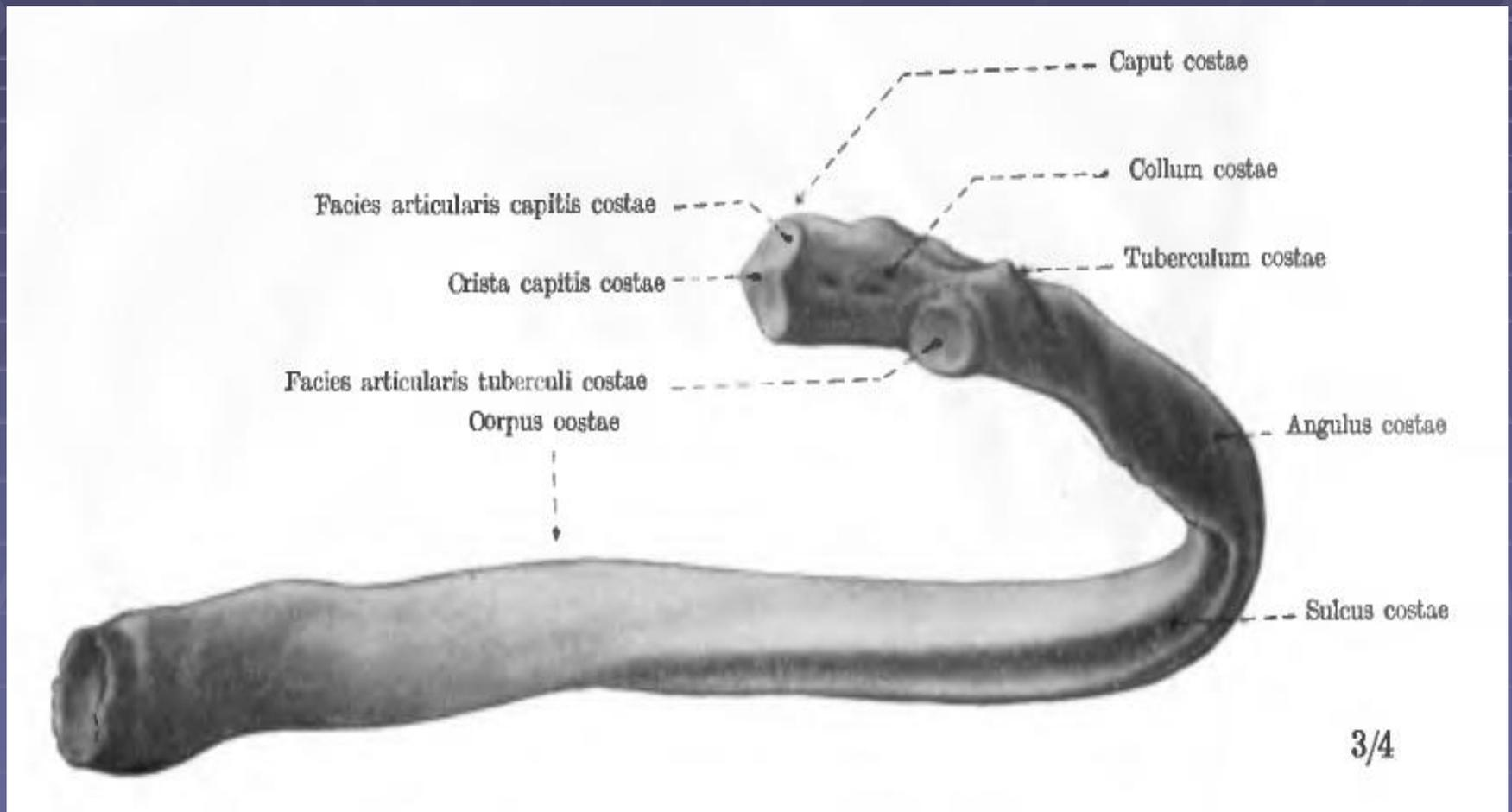

КЛЮЧИЦА

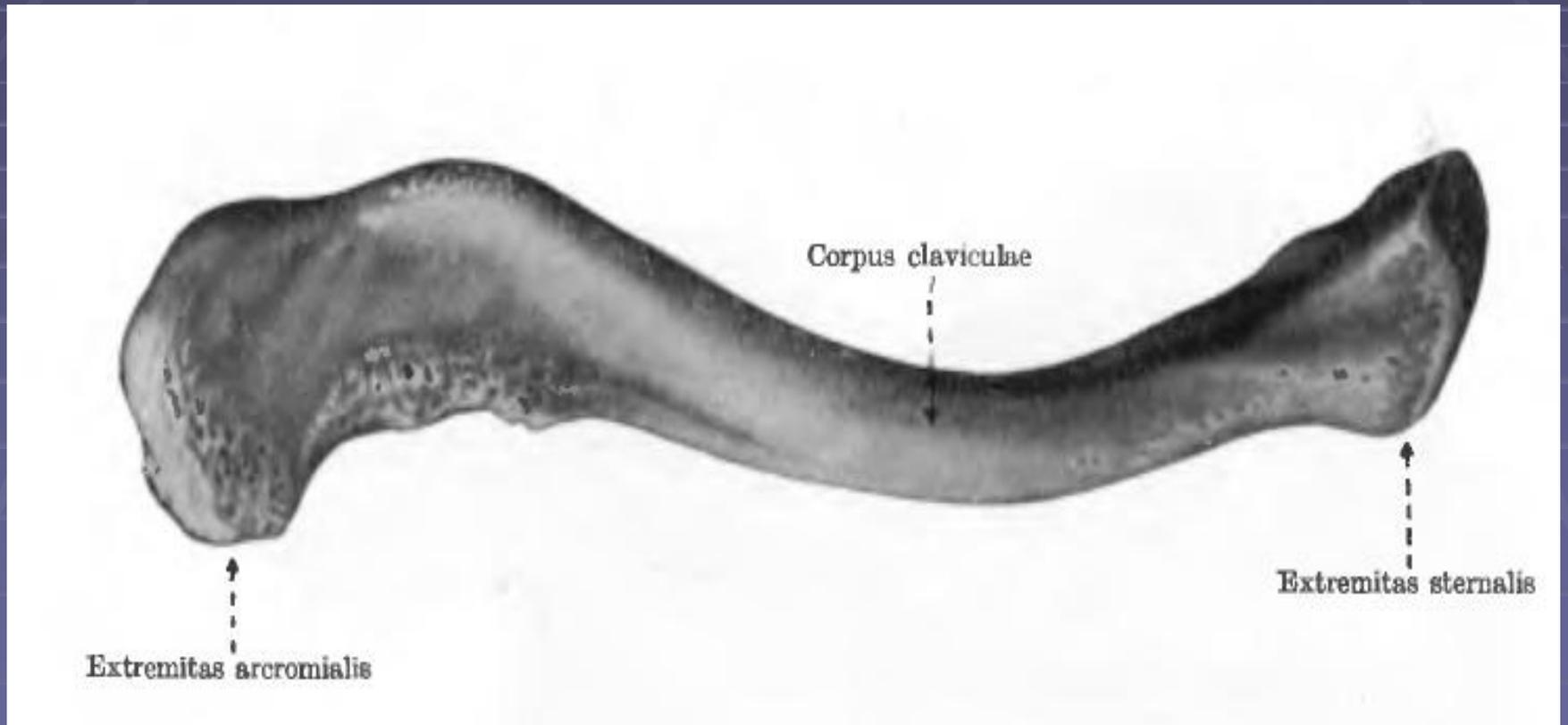

КЛЮЧИЦА

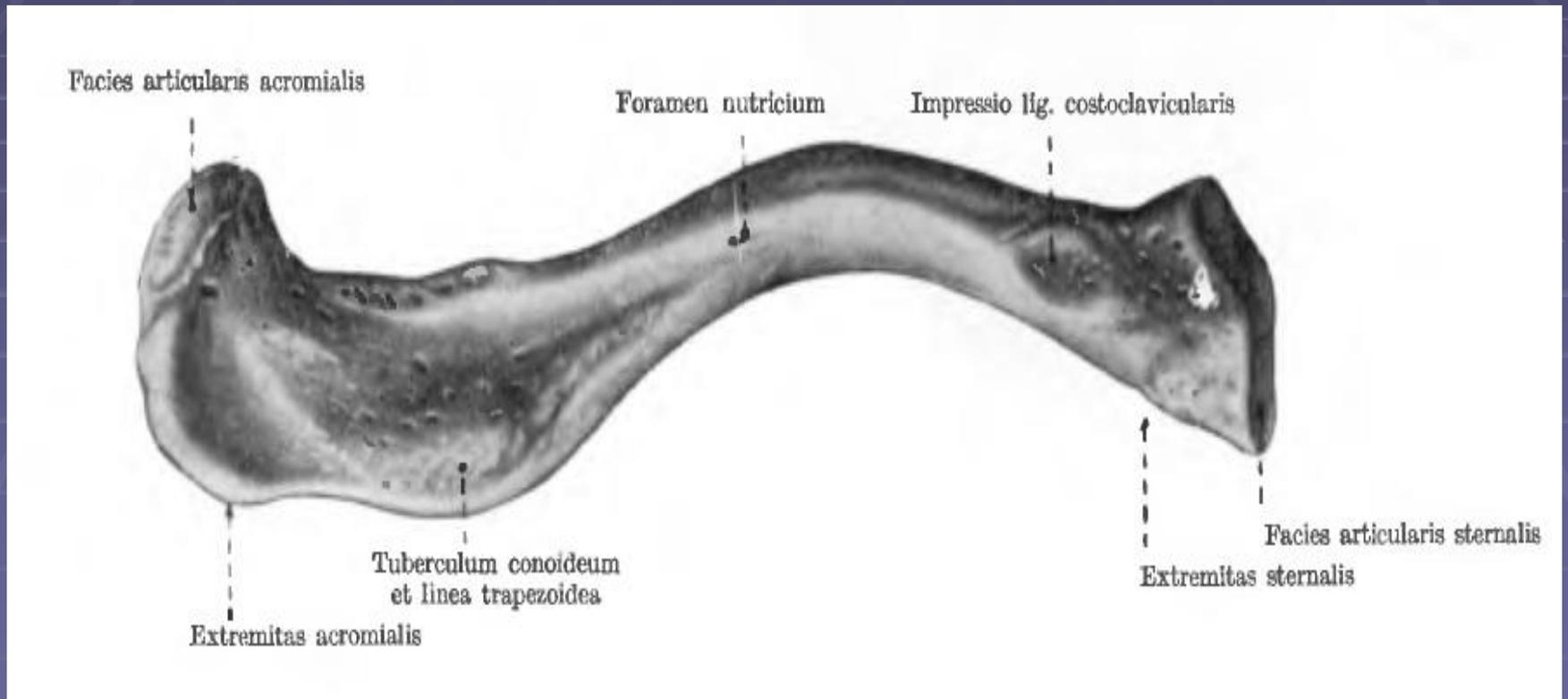

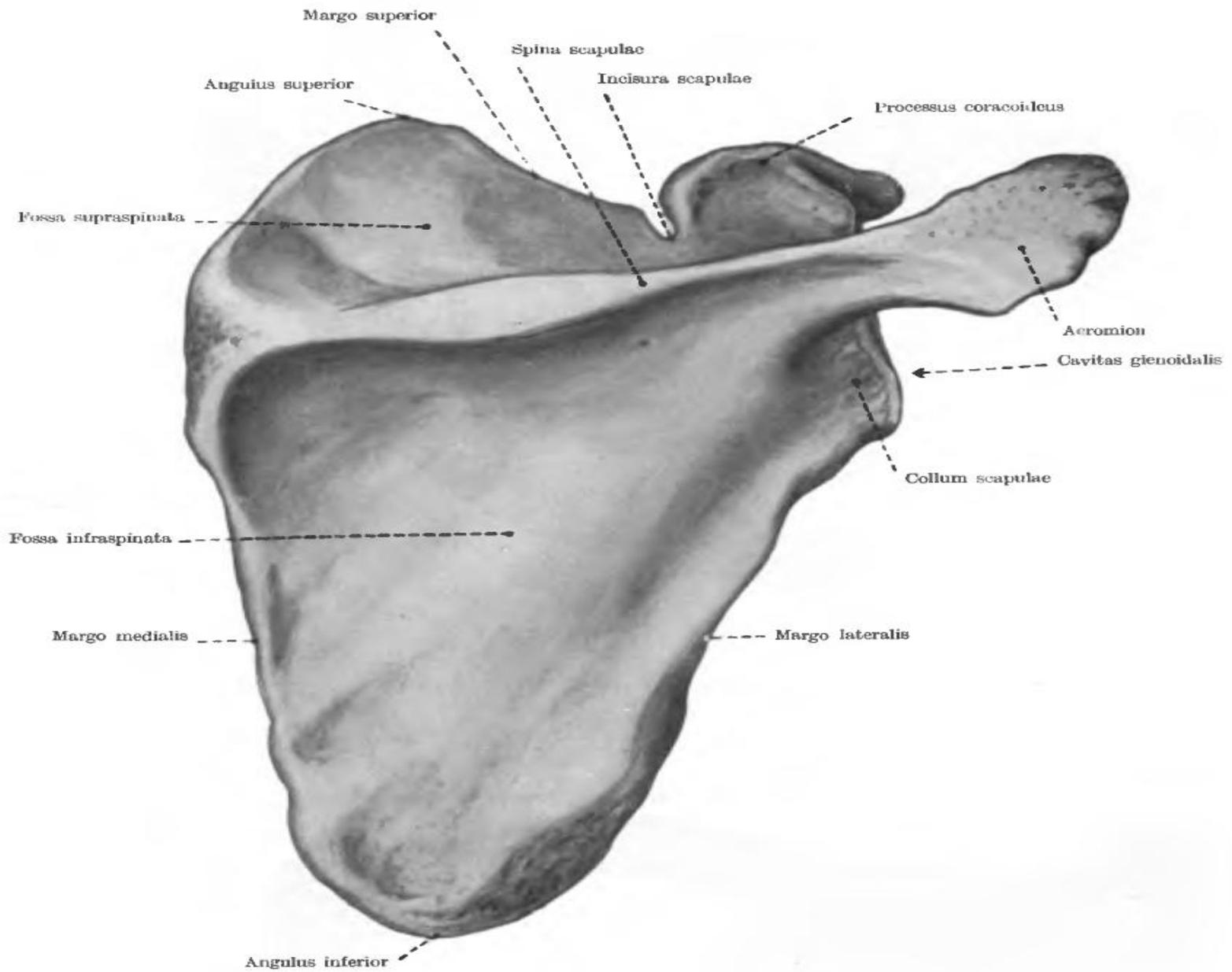

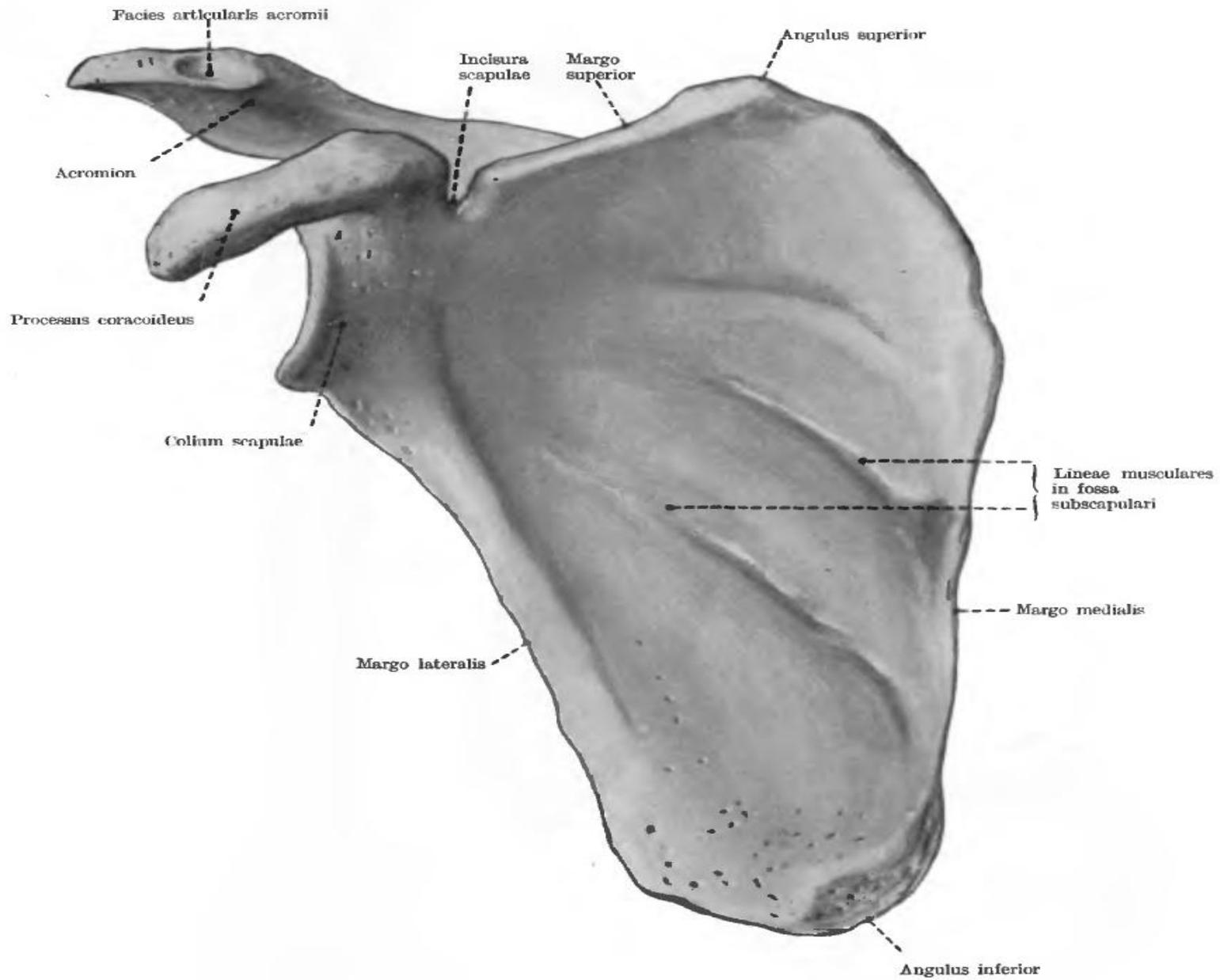

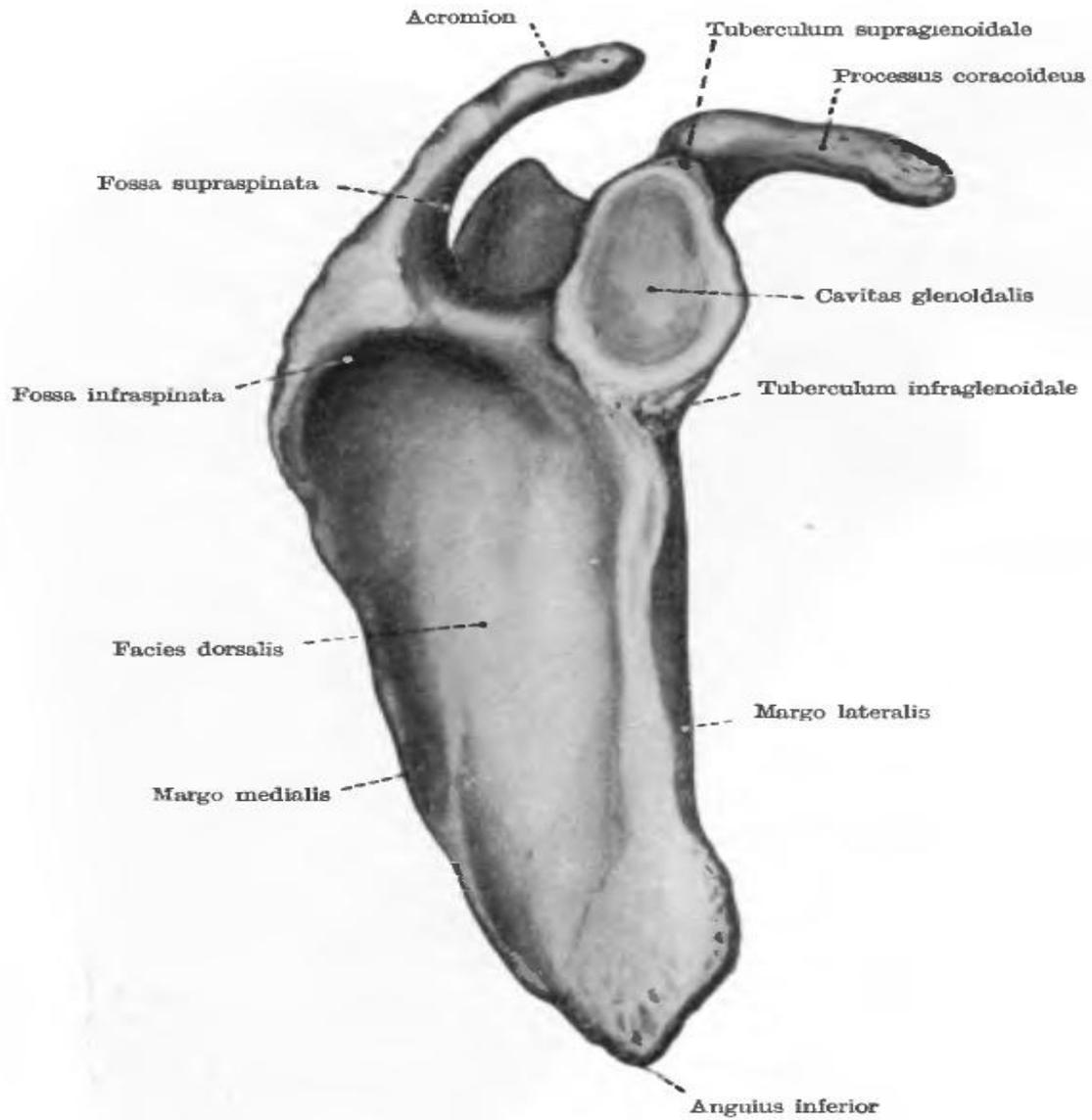

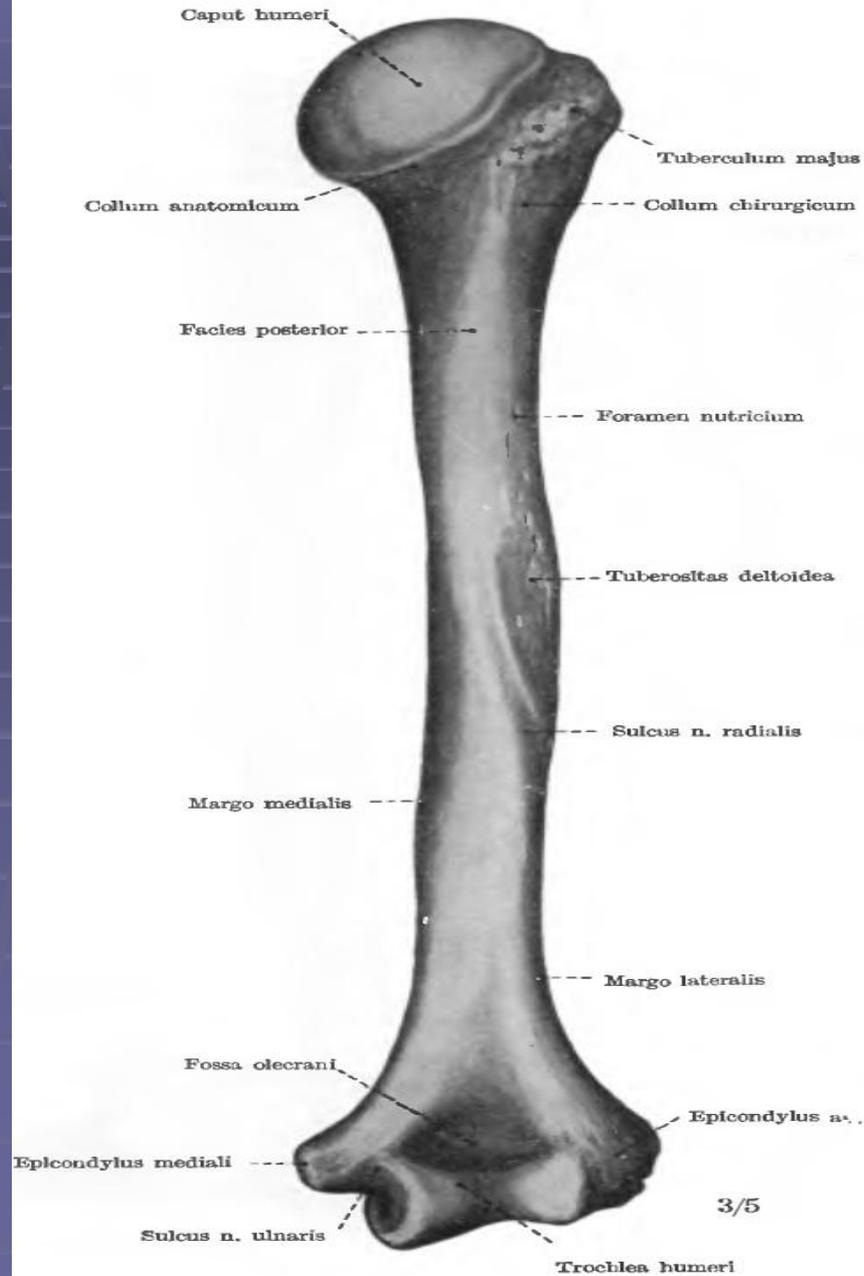

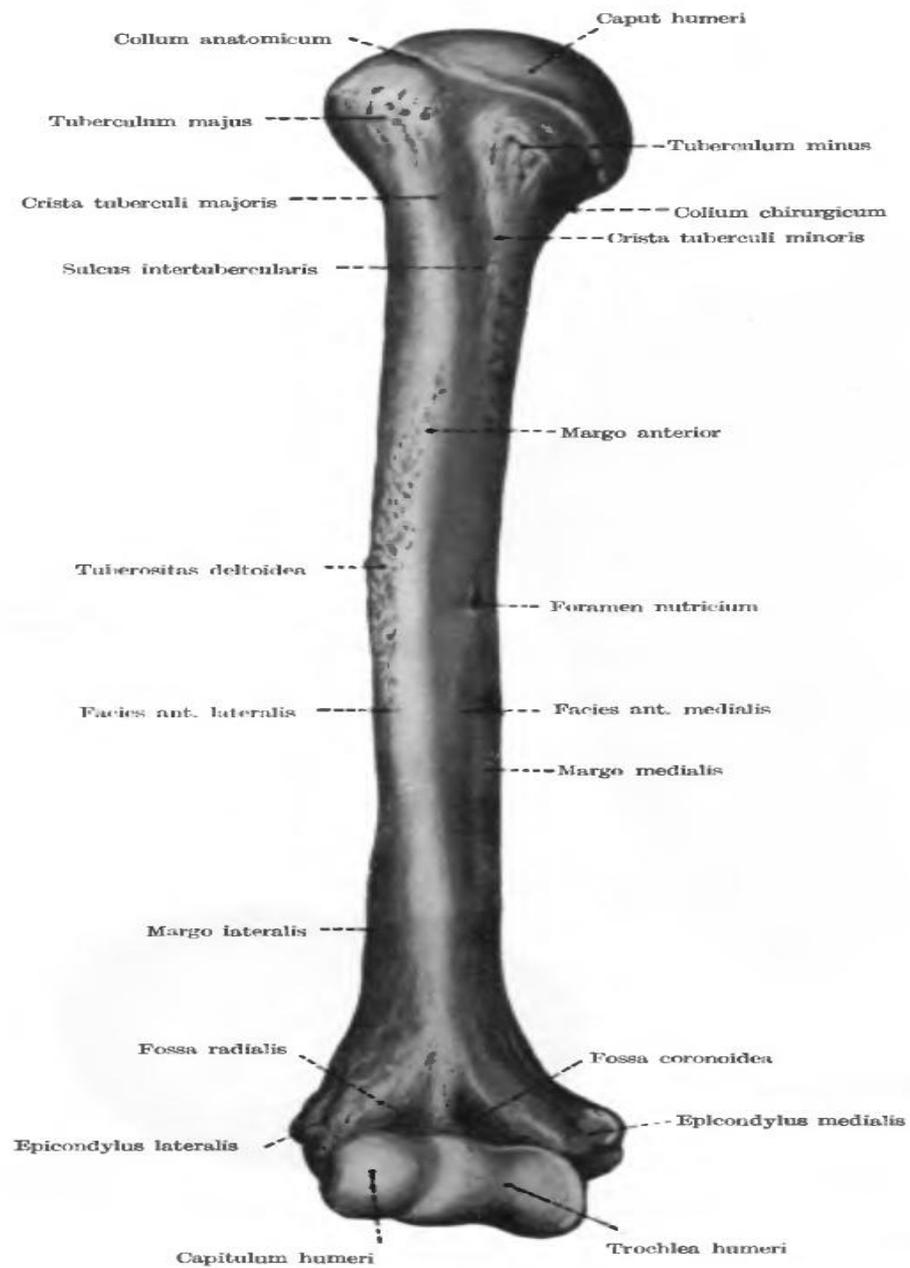

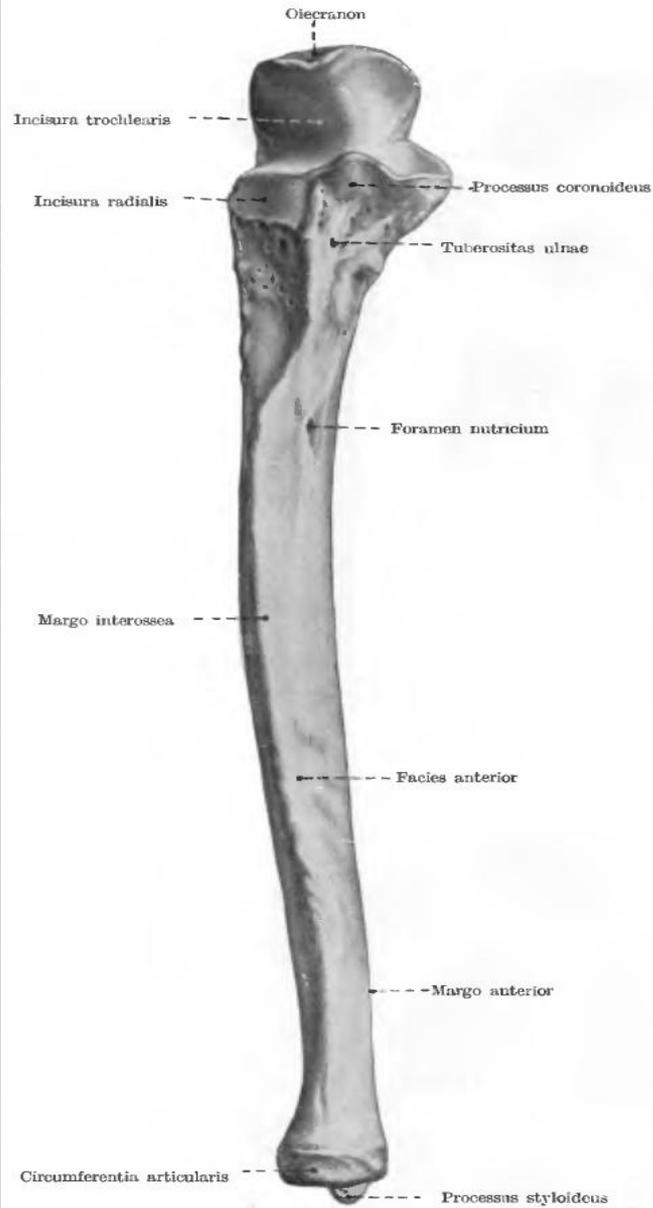

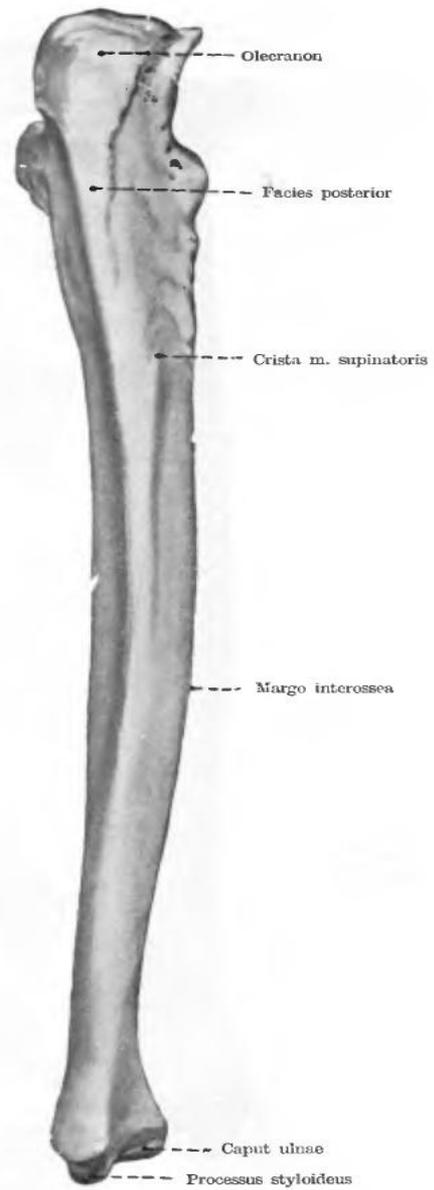

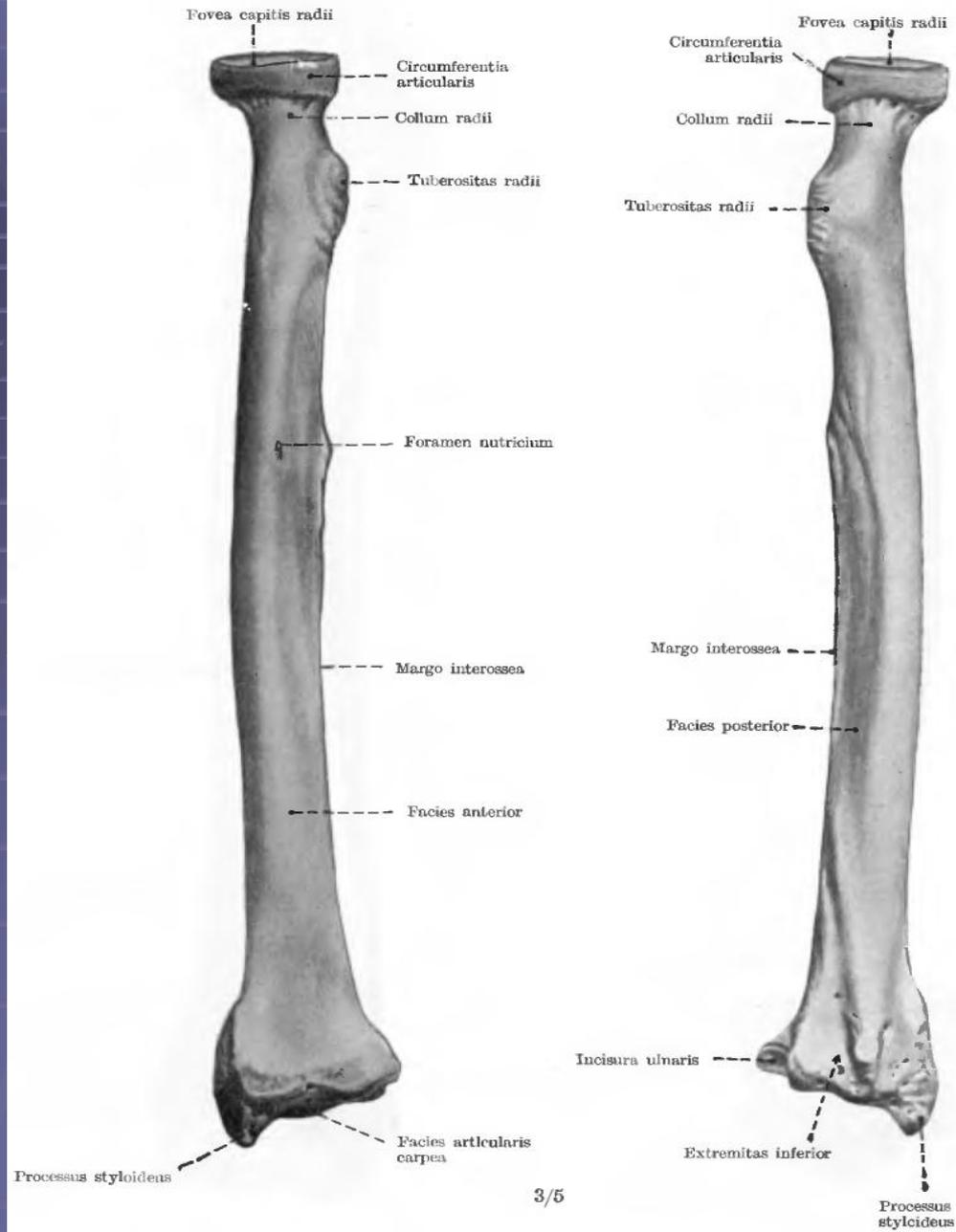

Запястье ладонная поверхность

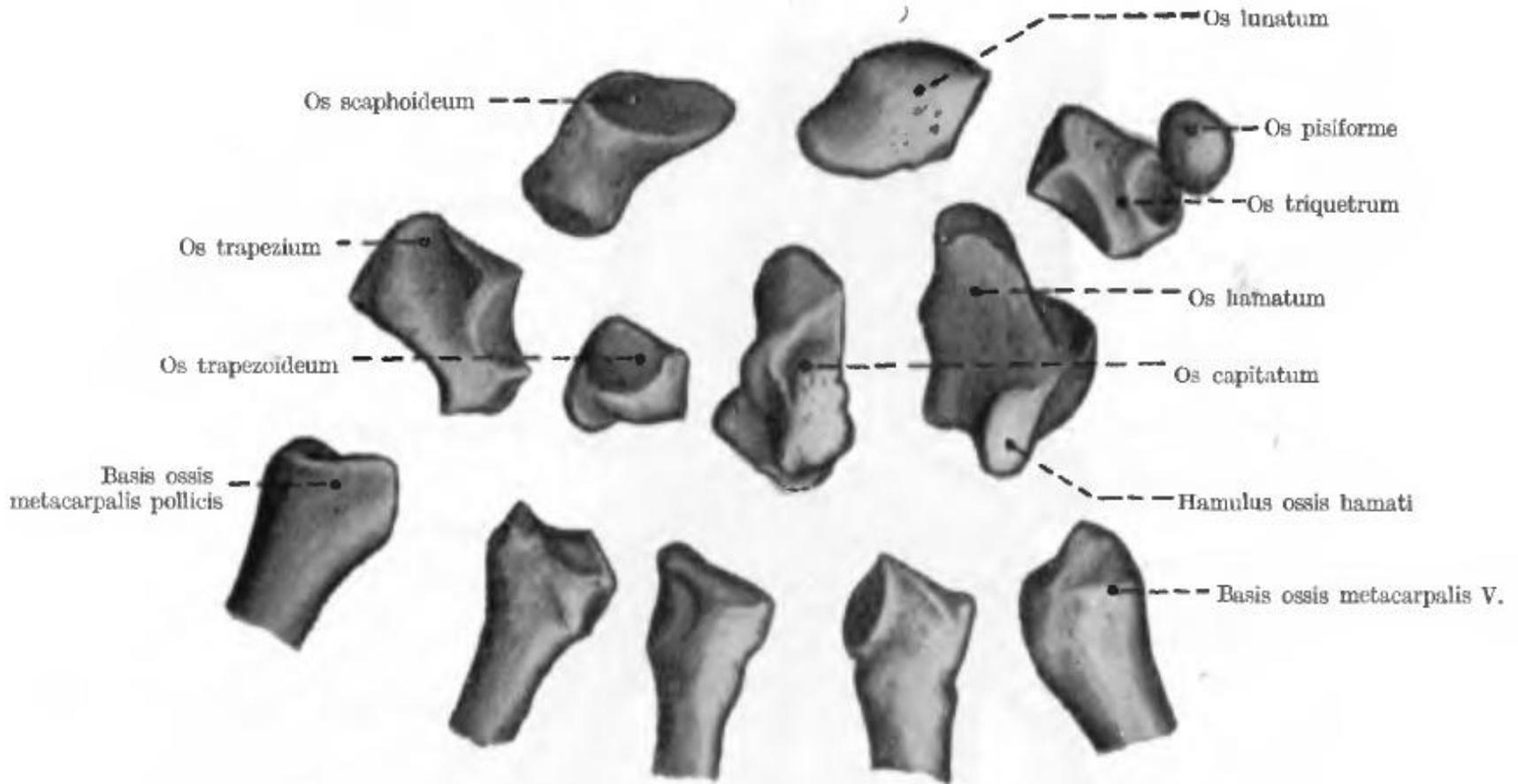

Запястье тыльная сторона

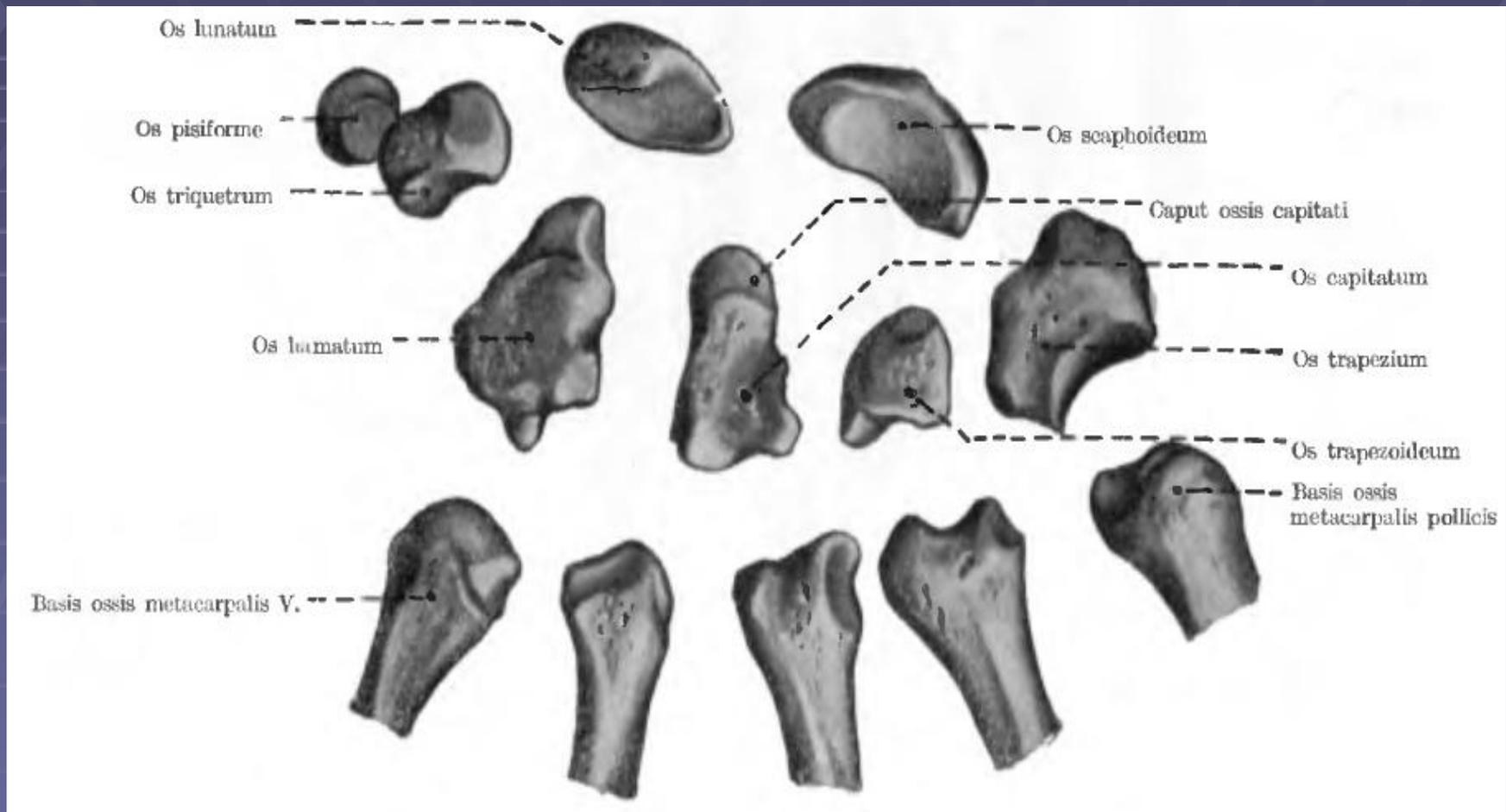

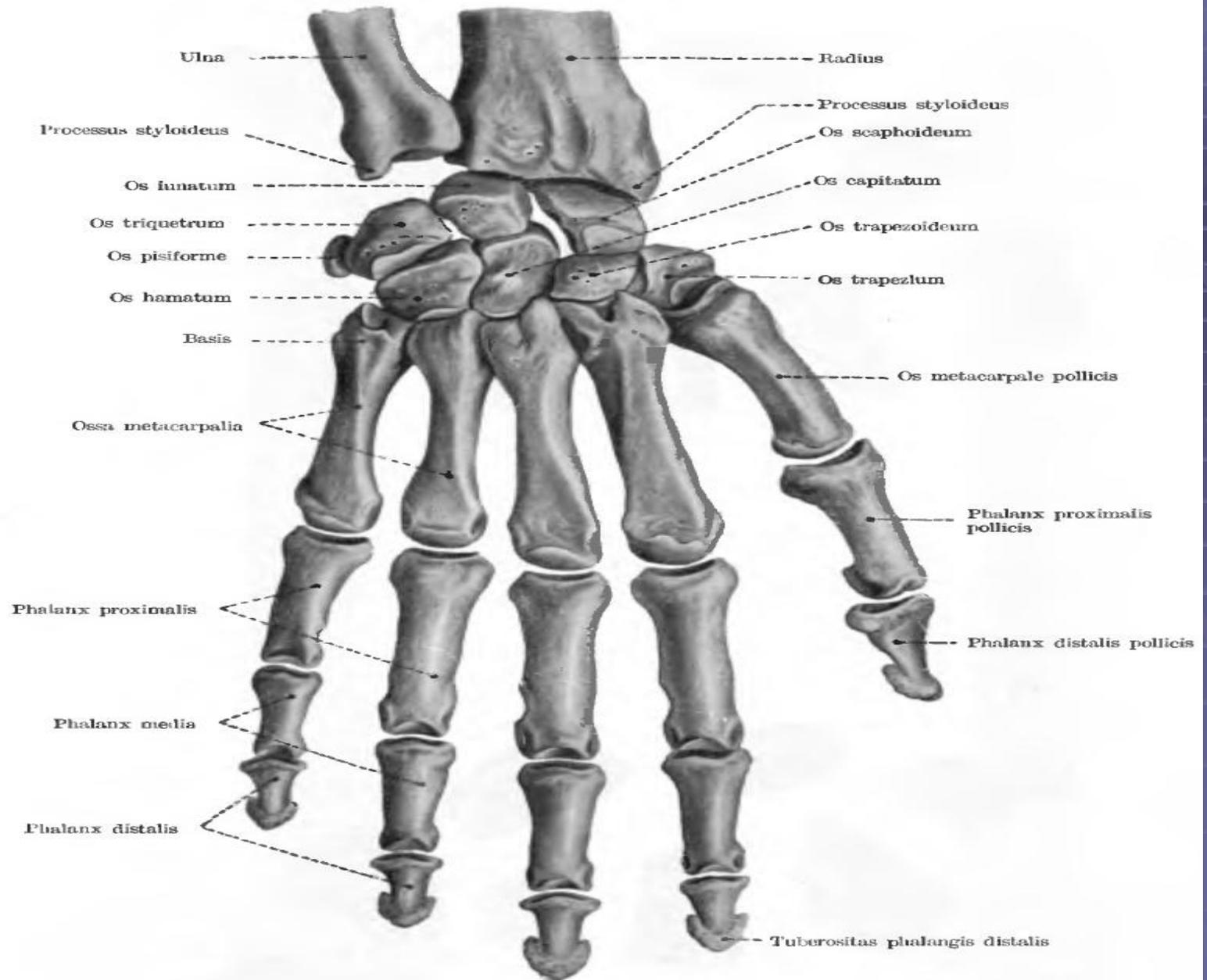

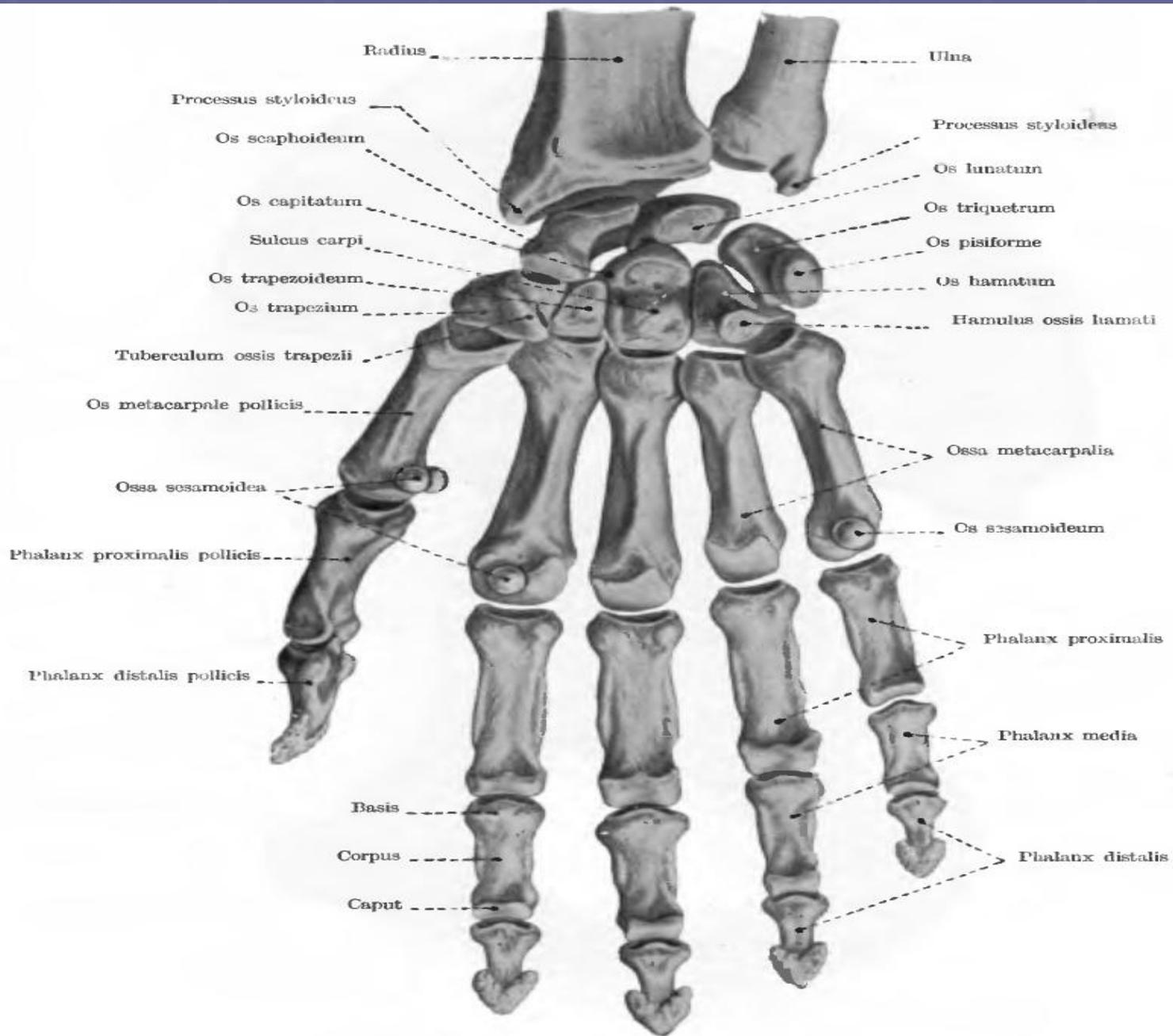

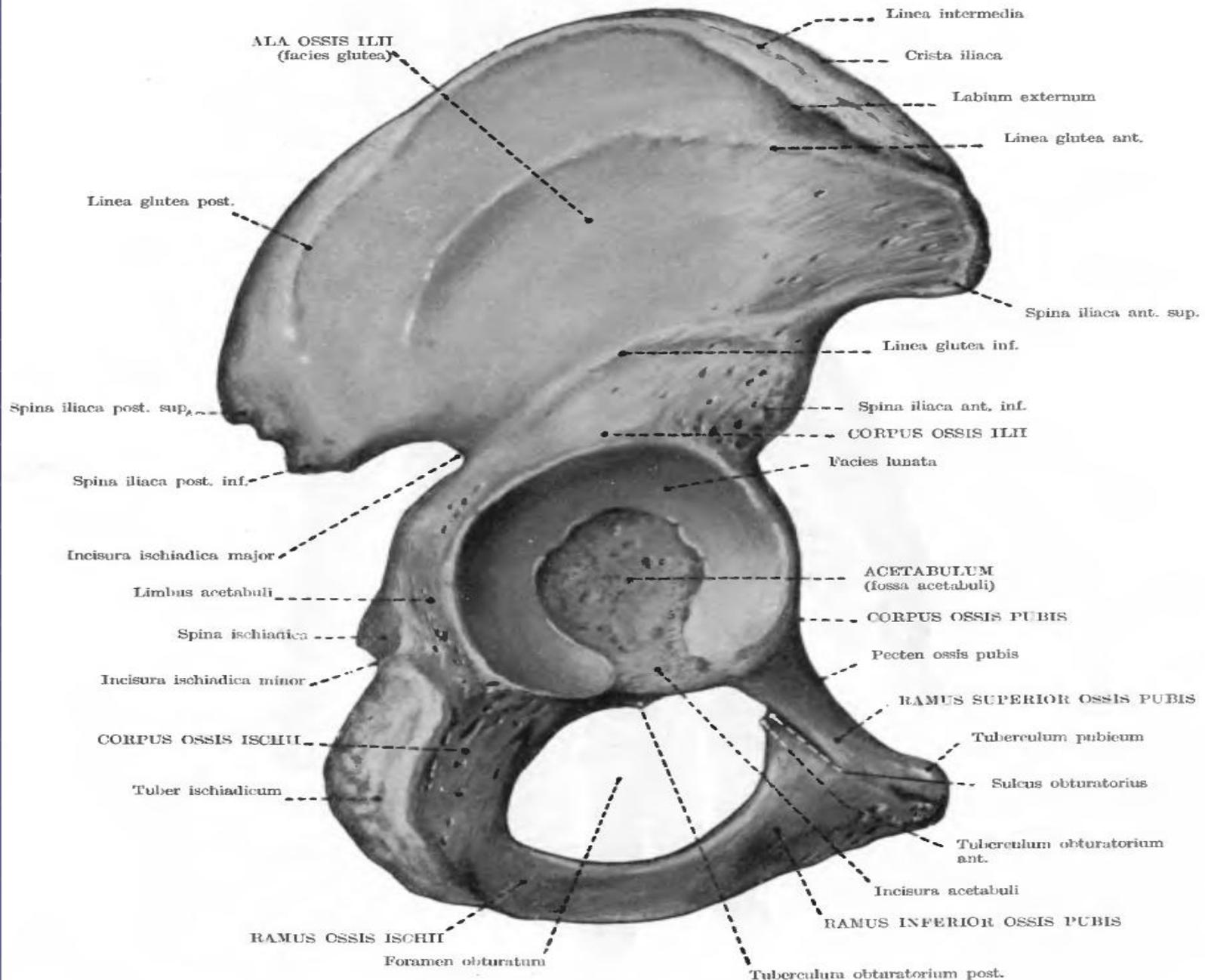

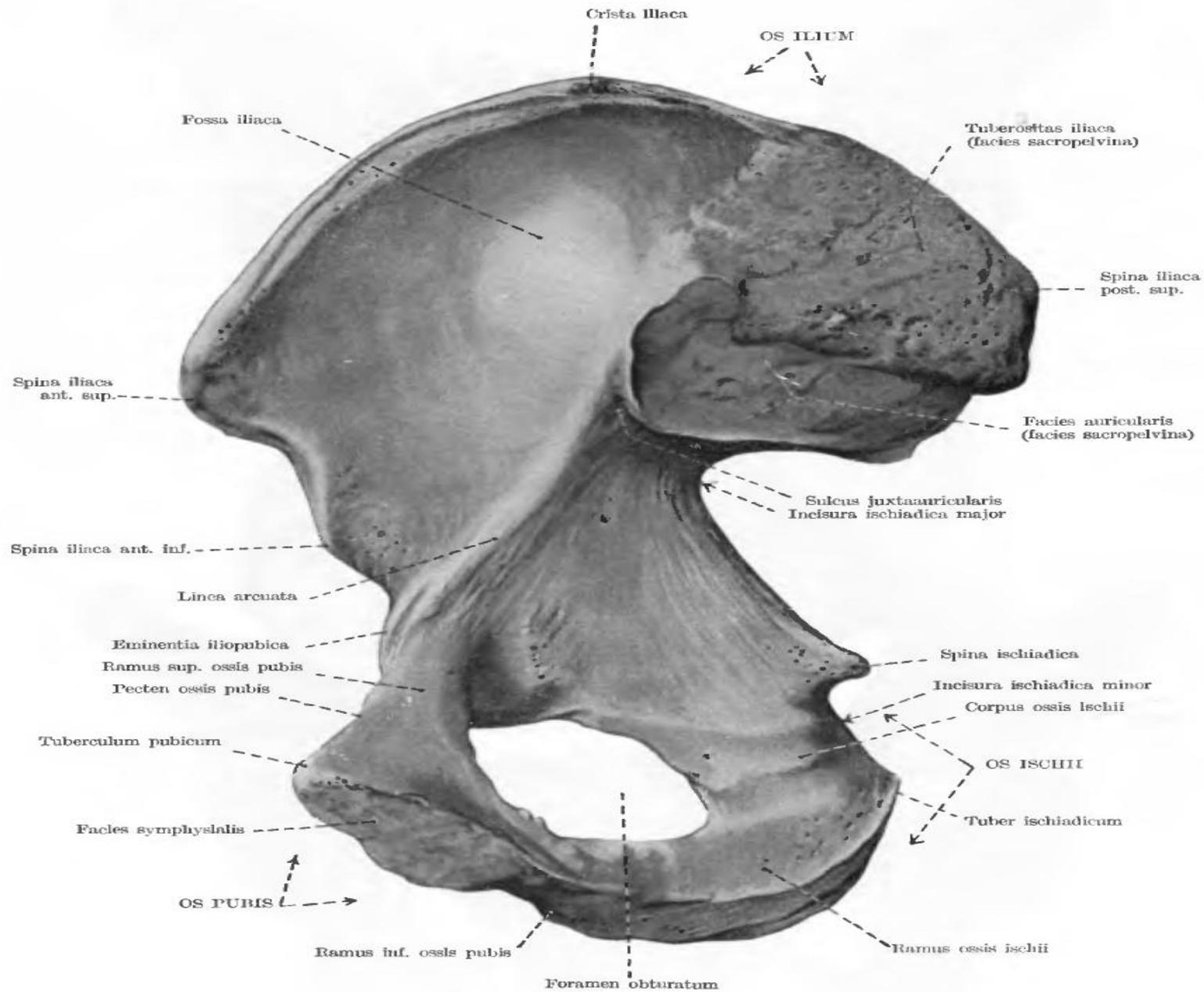

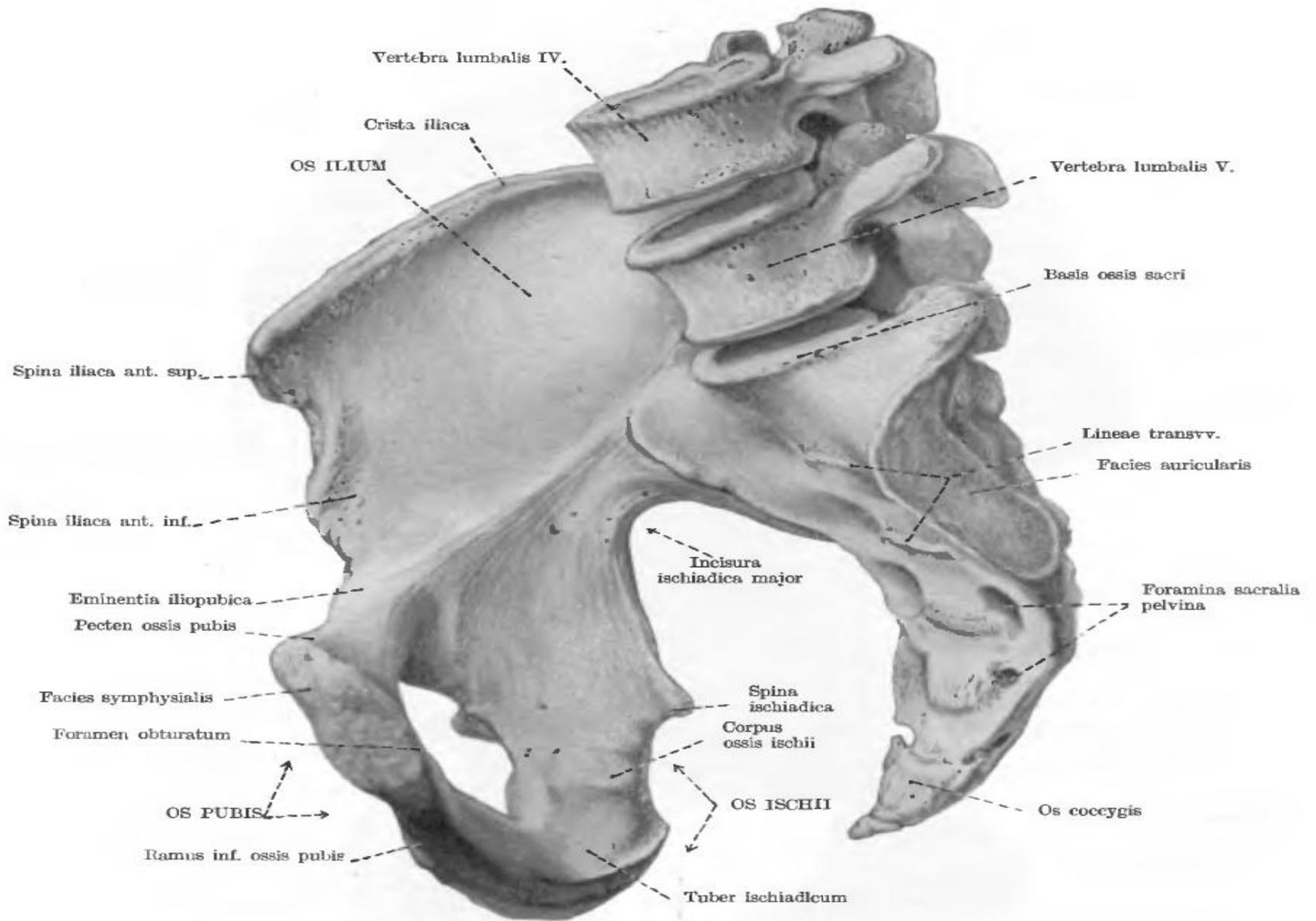

Таз мужчины



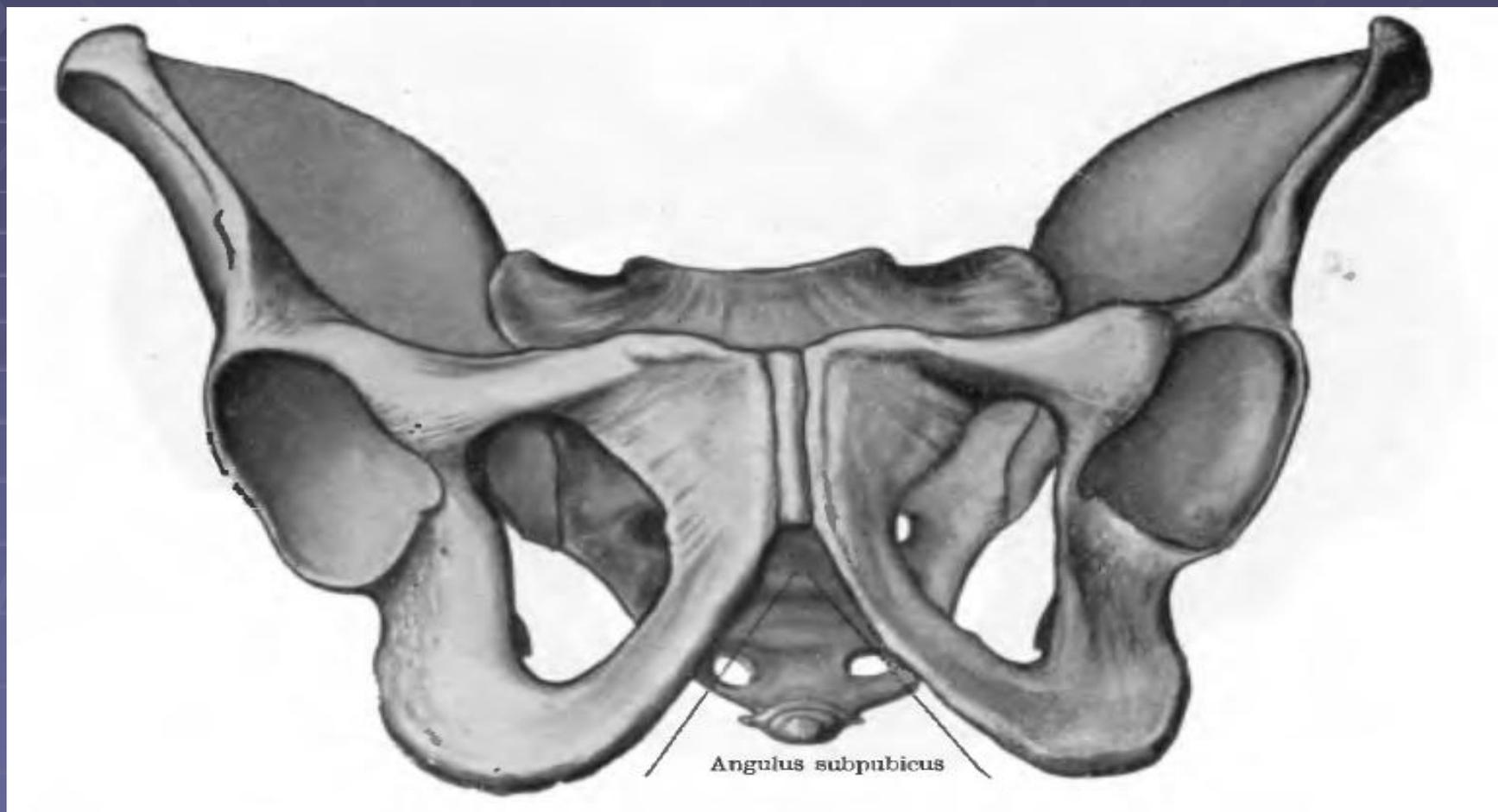

Таз женщины



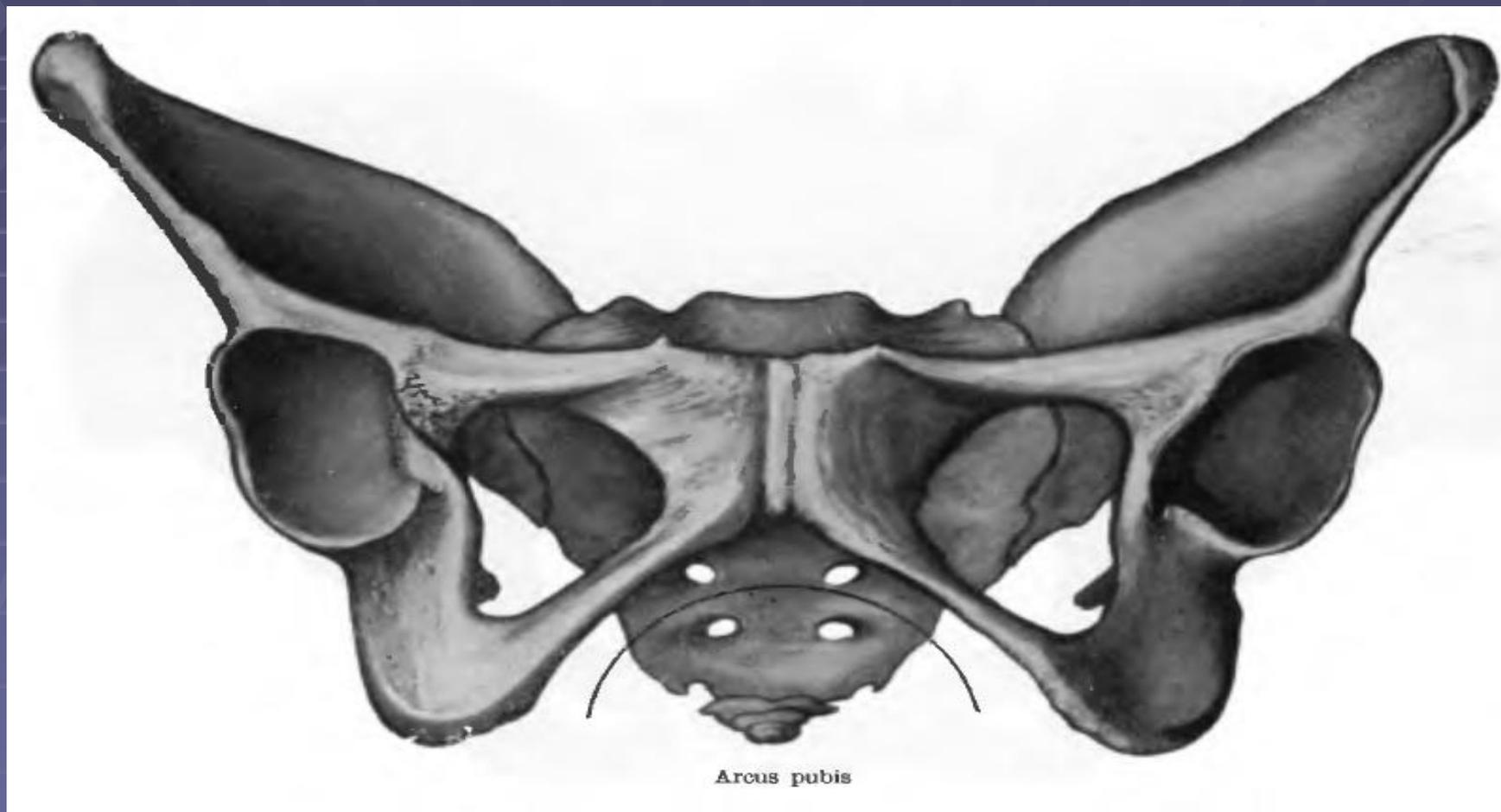

Таз мужчины



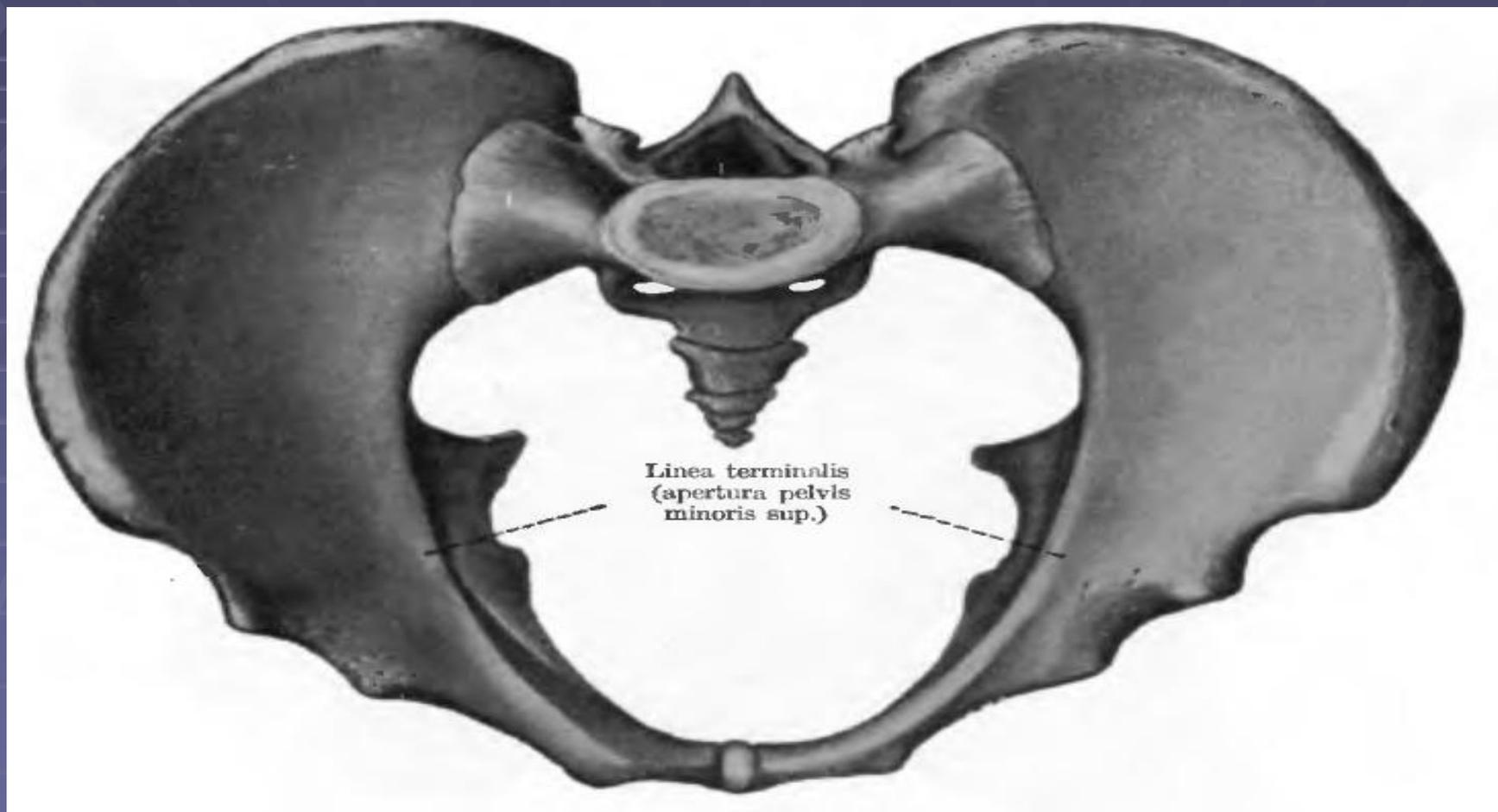

Таз женщины



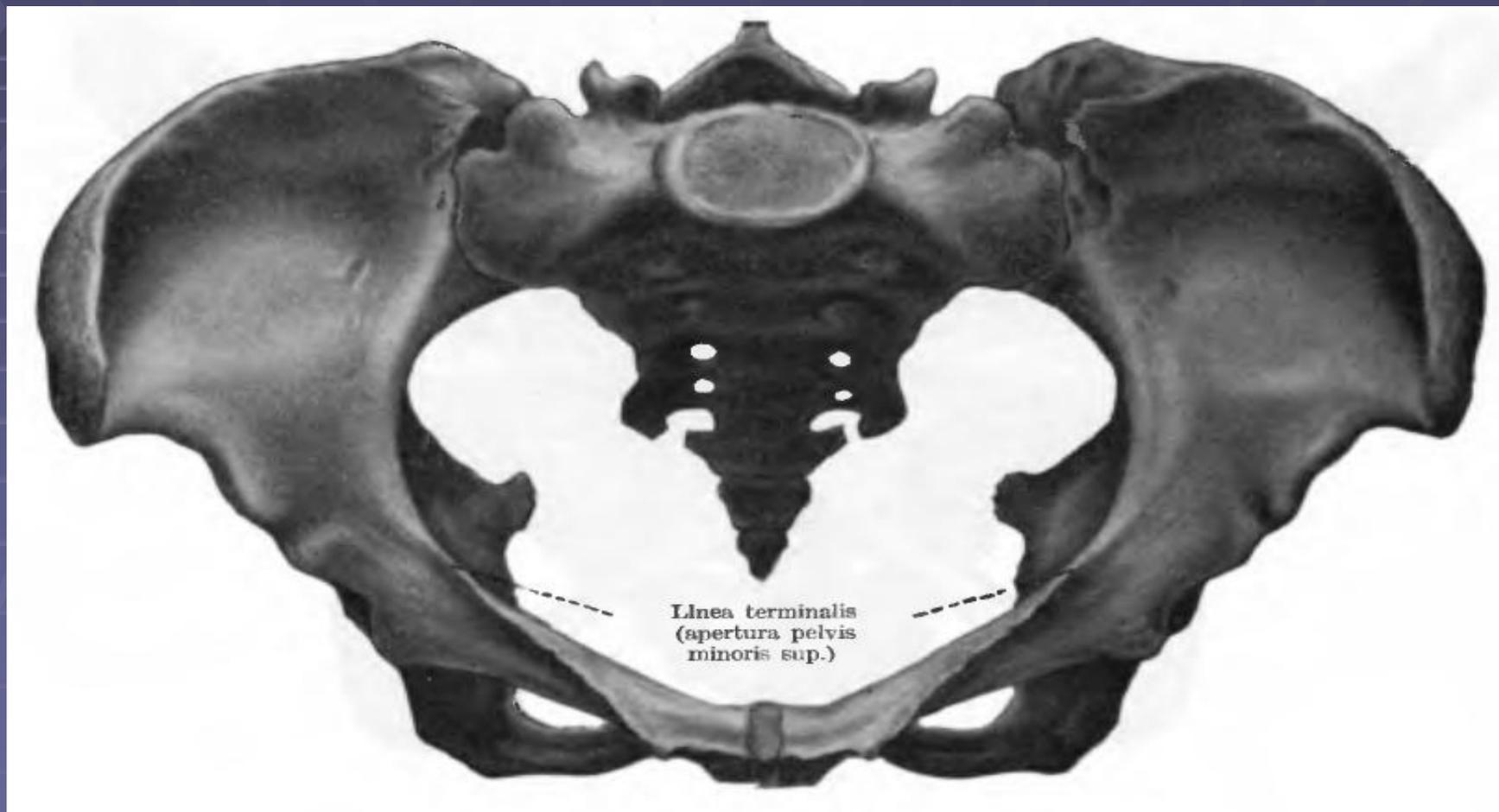

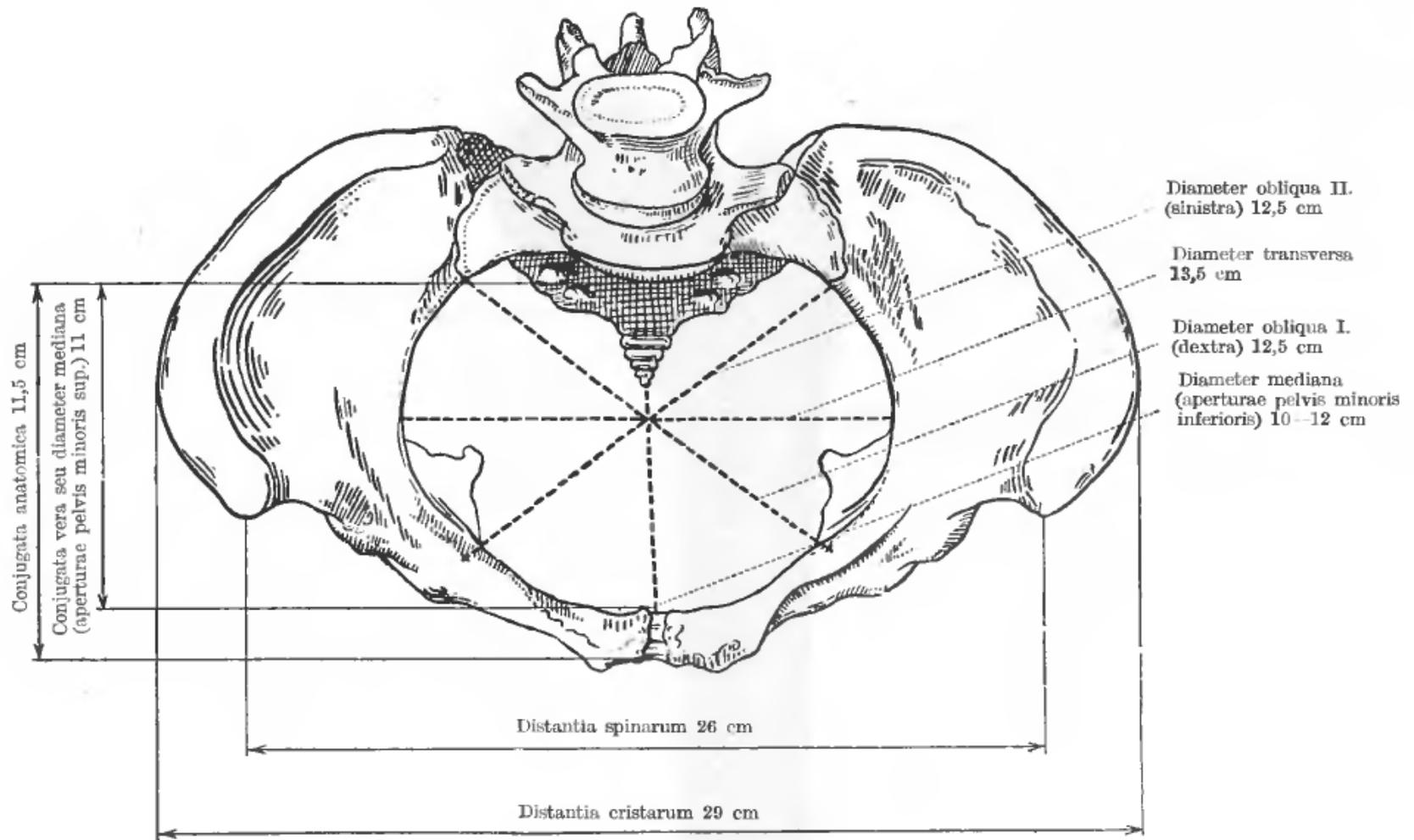

Fig. 125. DIMENSIONES PELVIS FEMININAE I.
(aspectus superior)

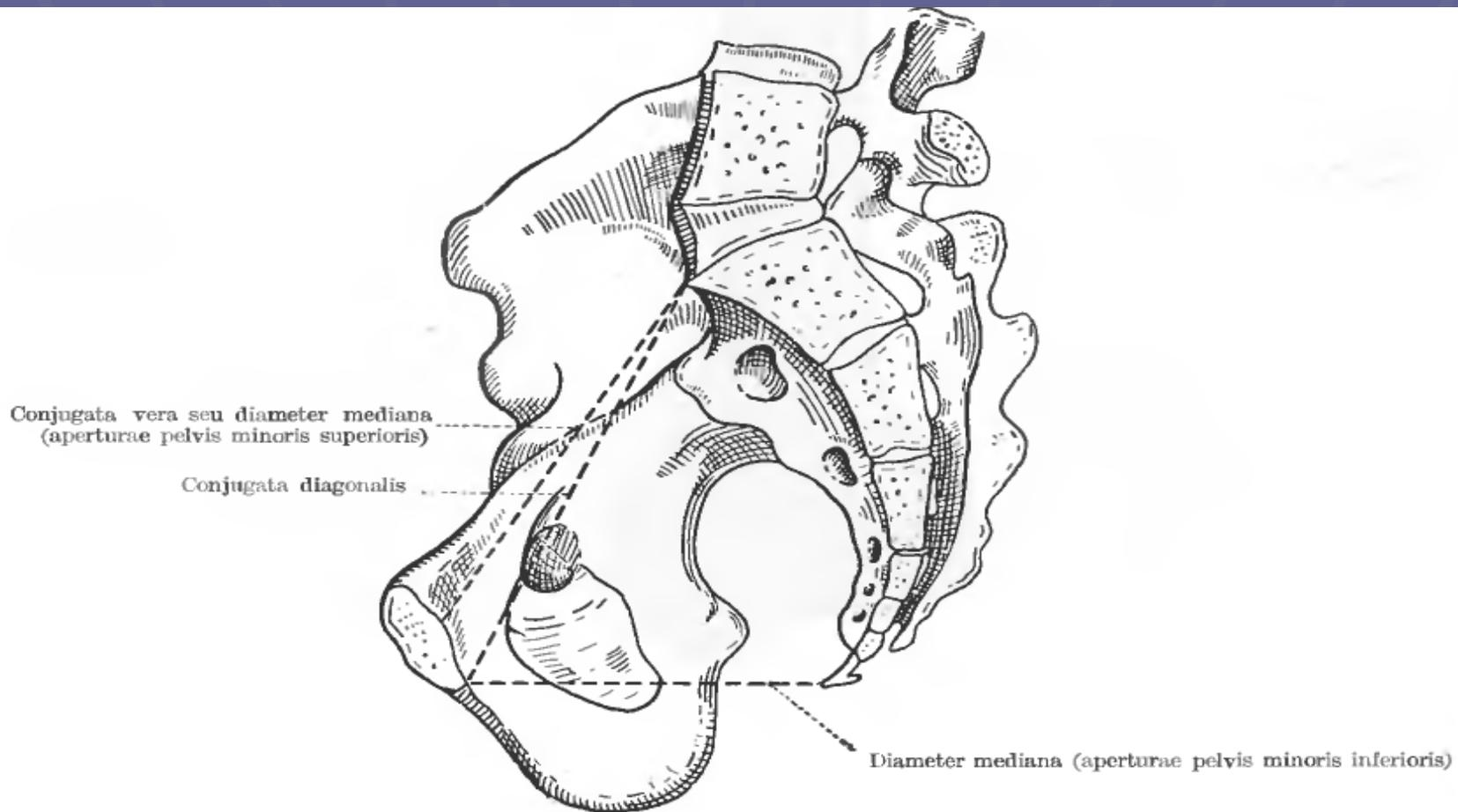

Fig. 126. DIMENSIONES PELVIS FEMININAE II.
(sectio sagittalis)

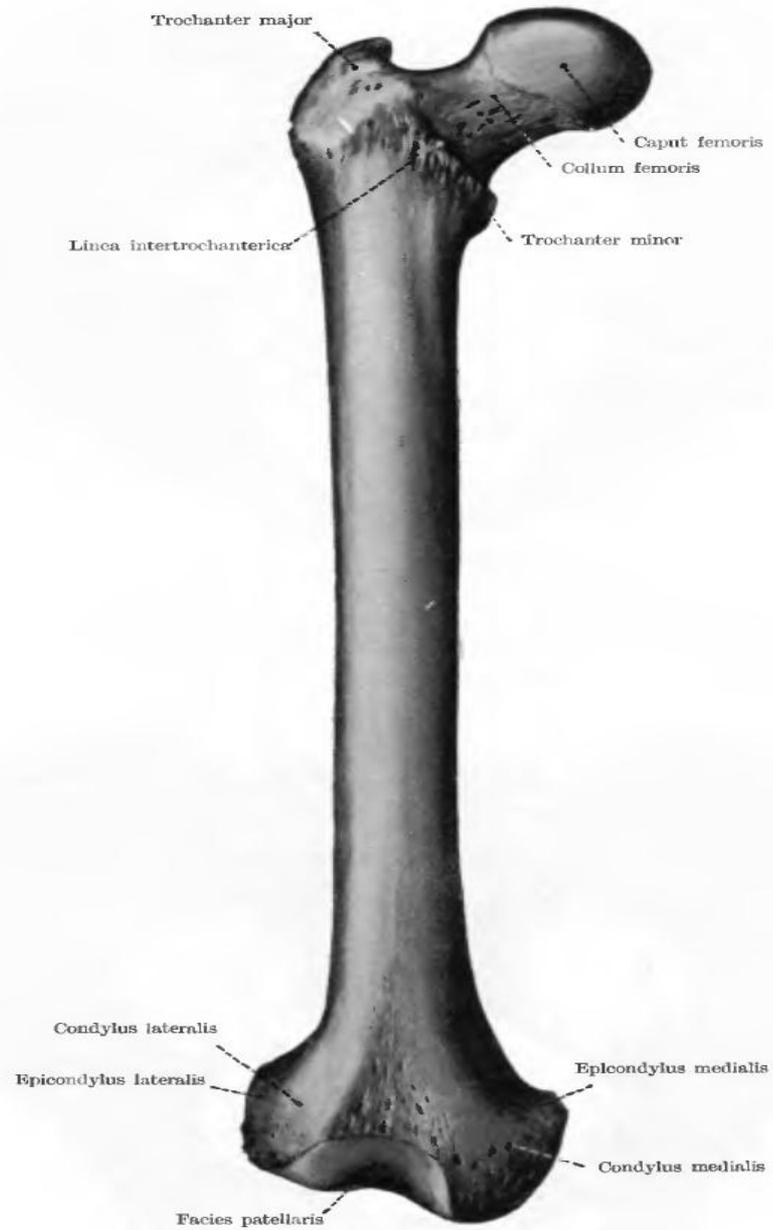

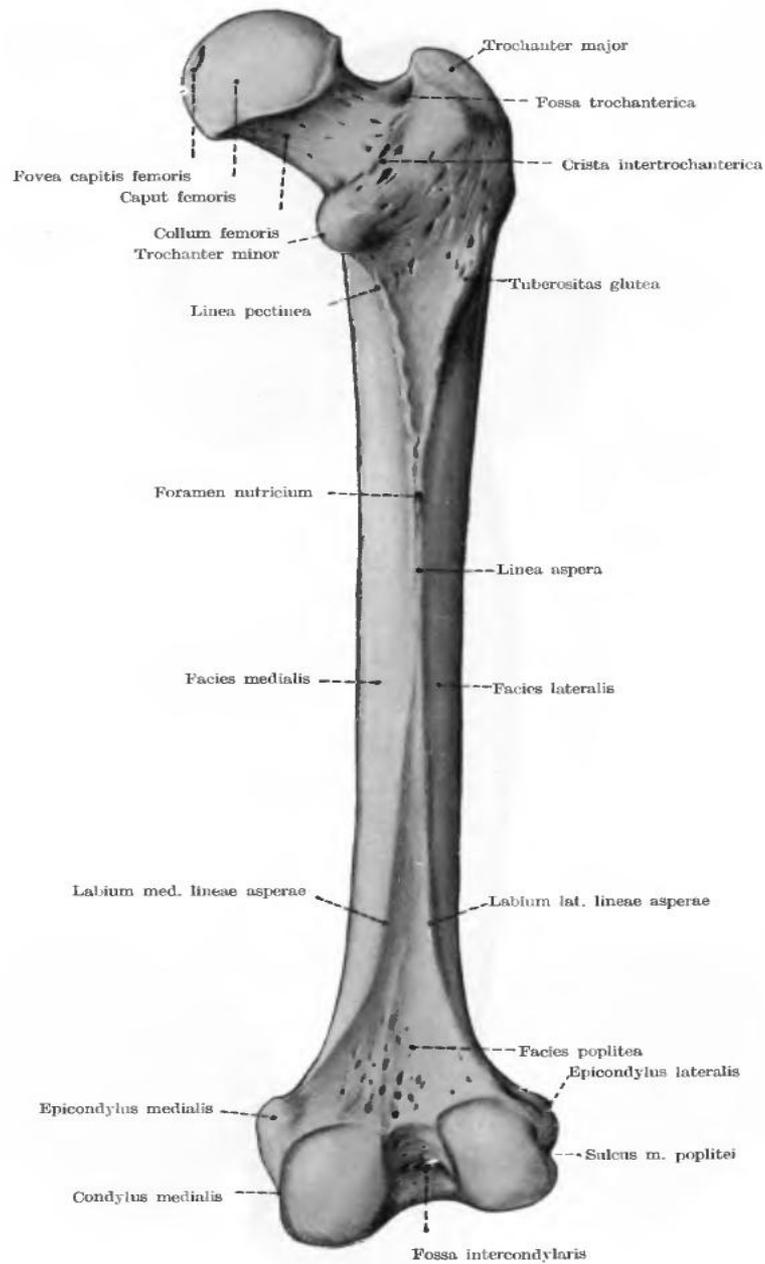

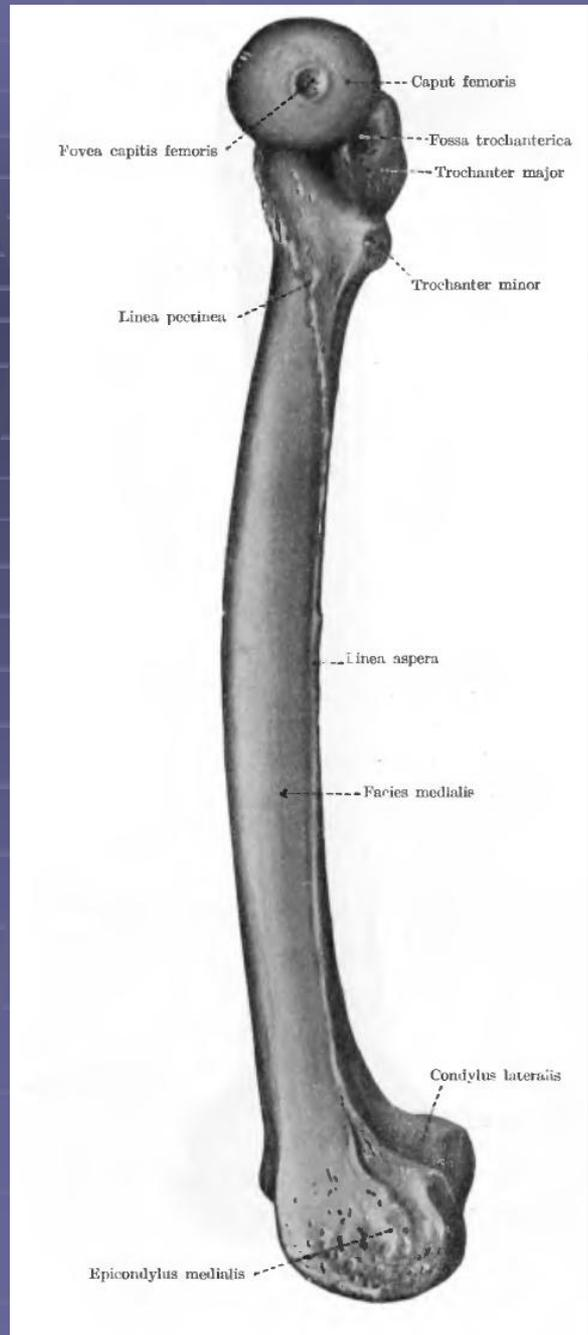

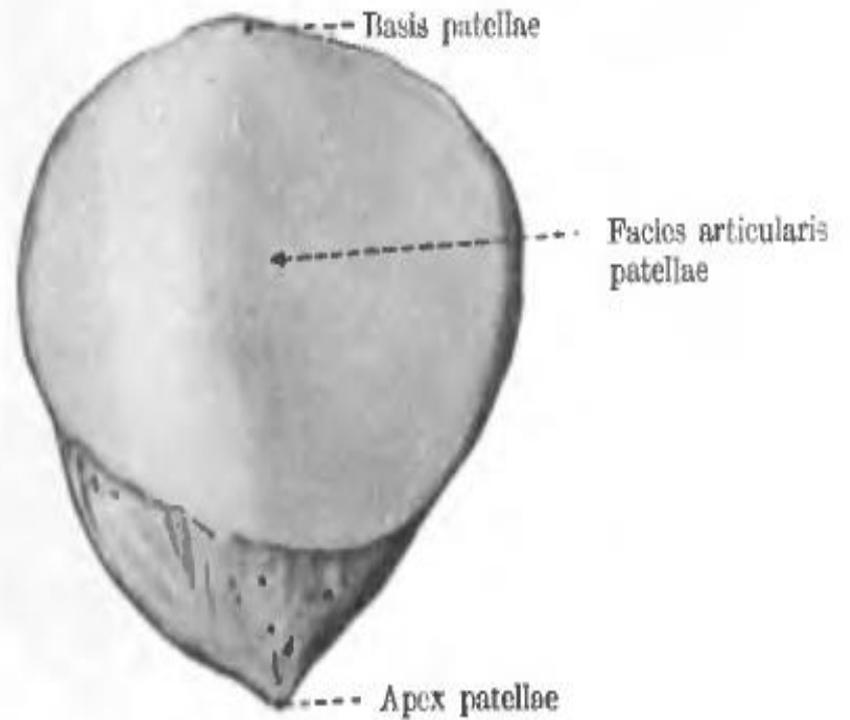

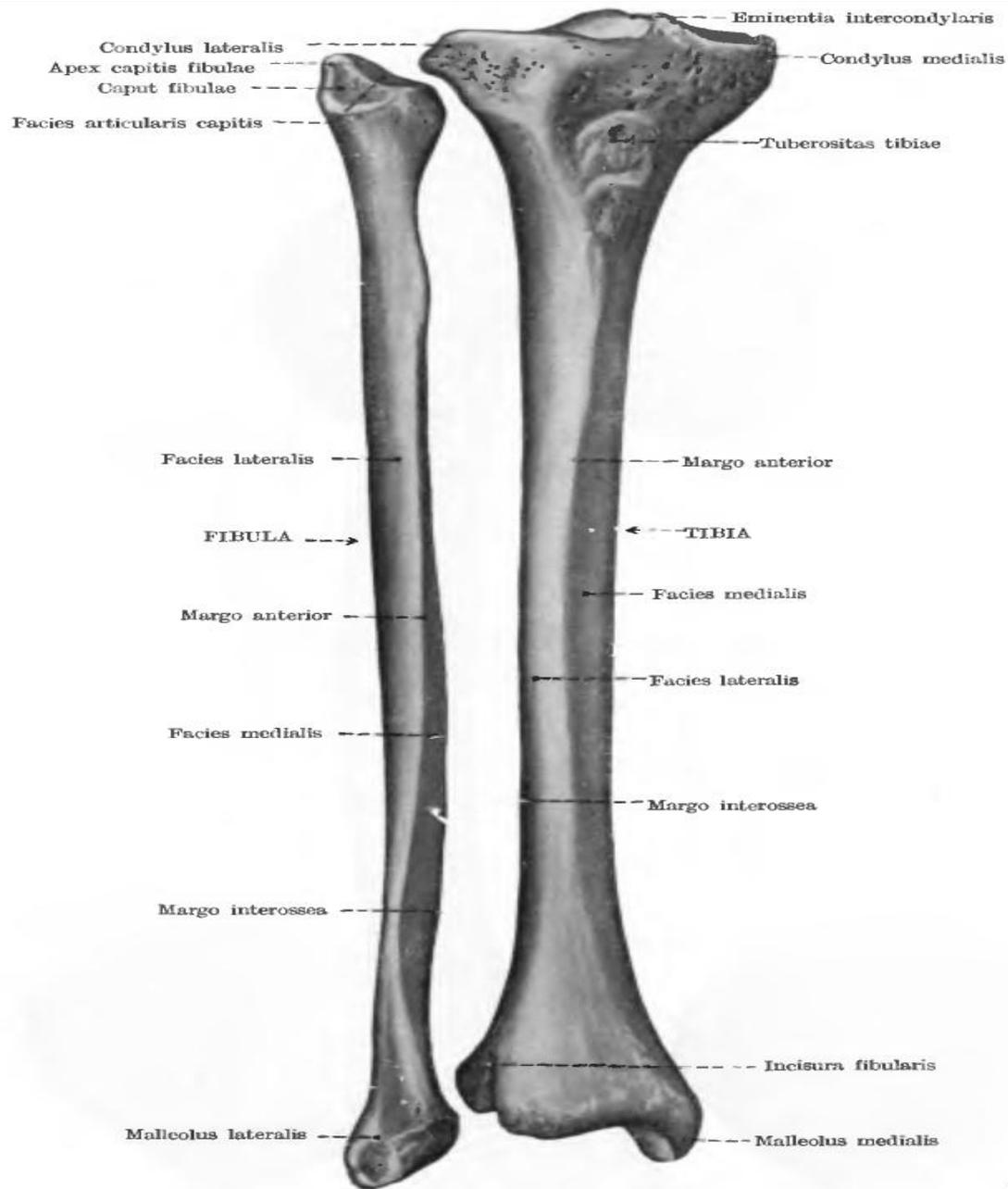

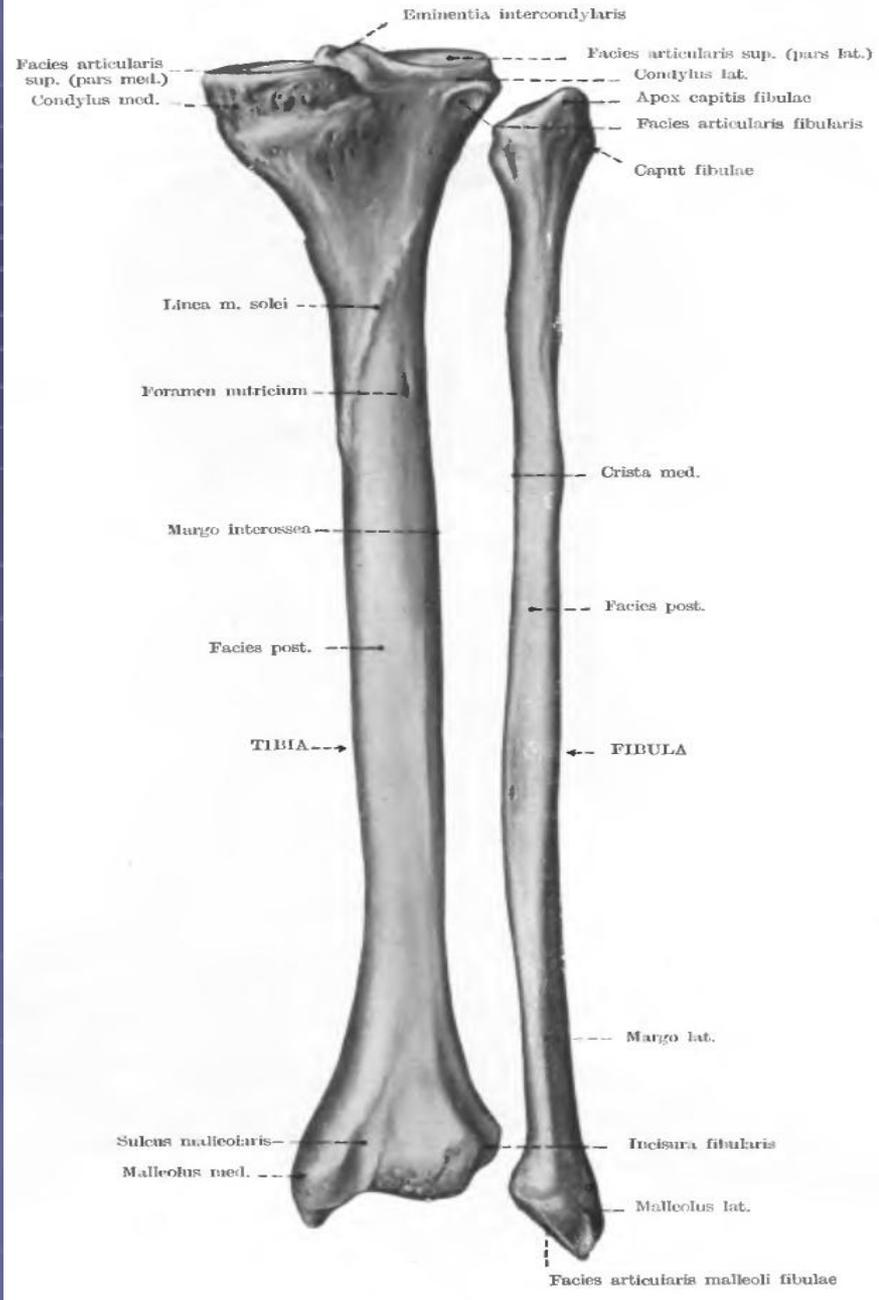

стопа

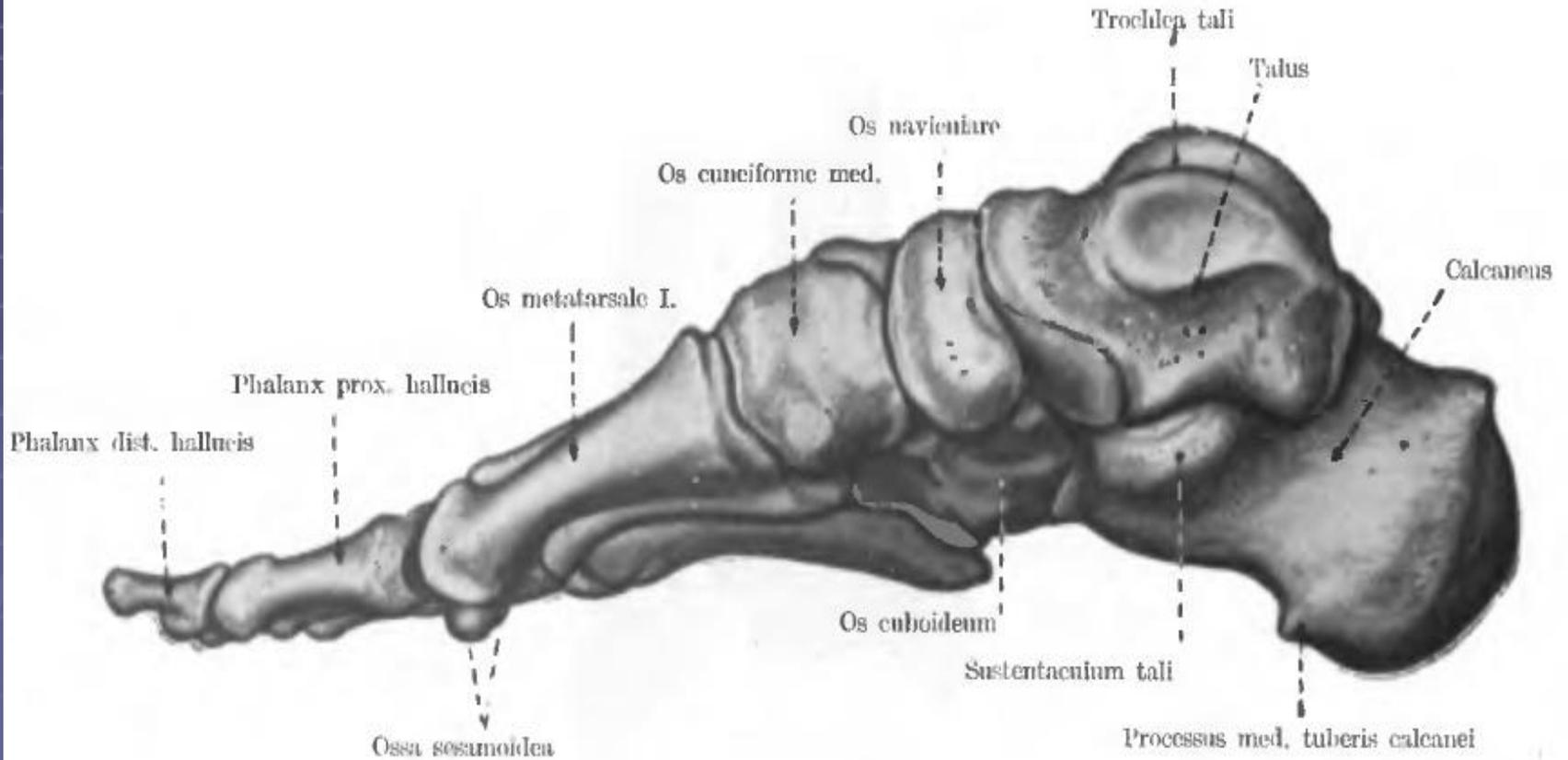

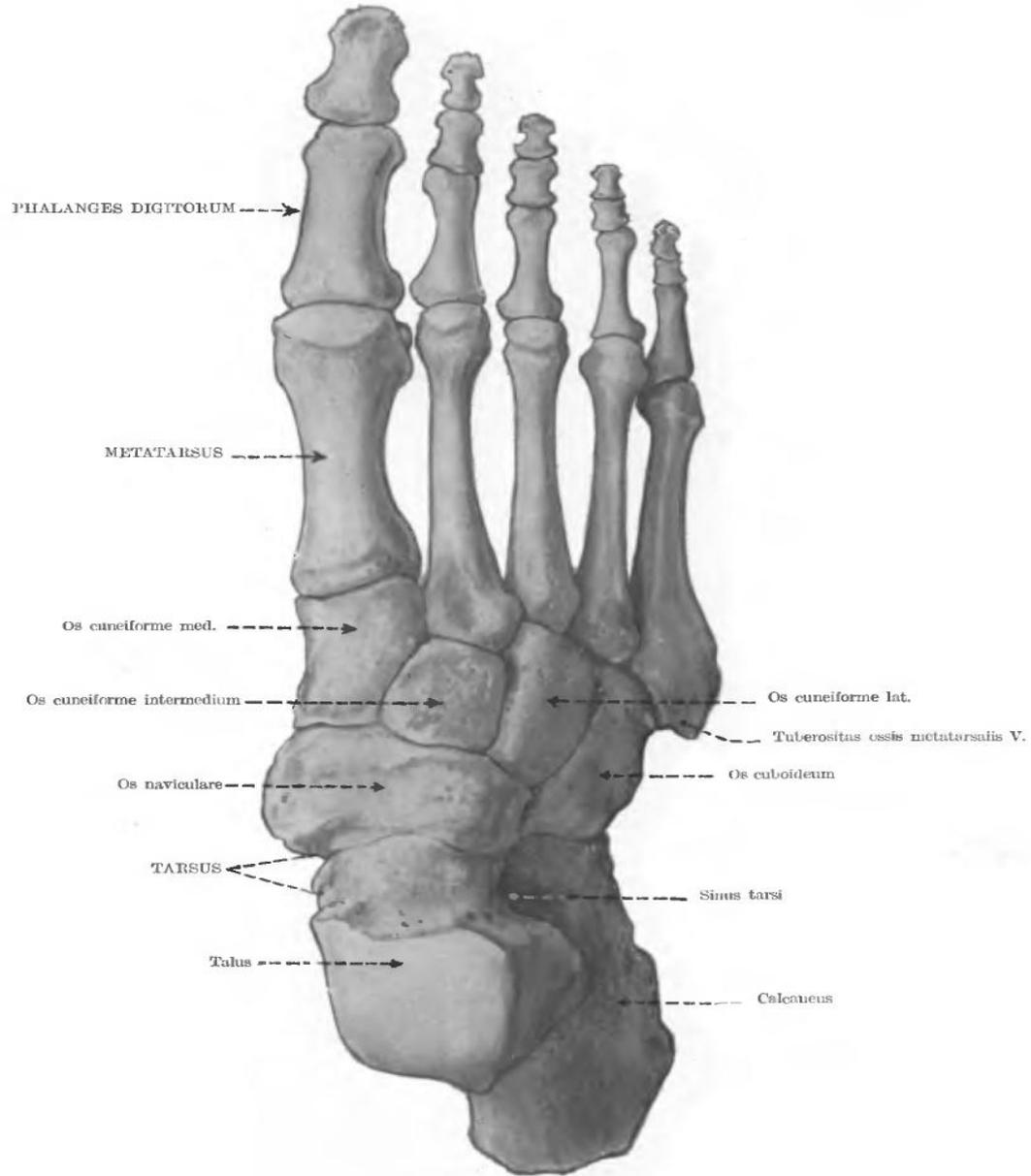

таллус

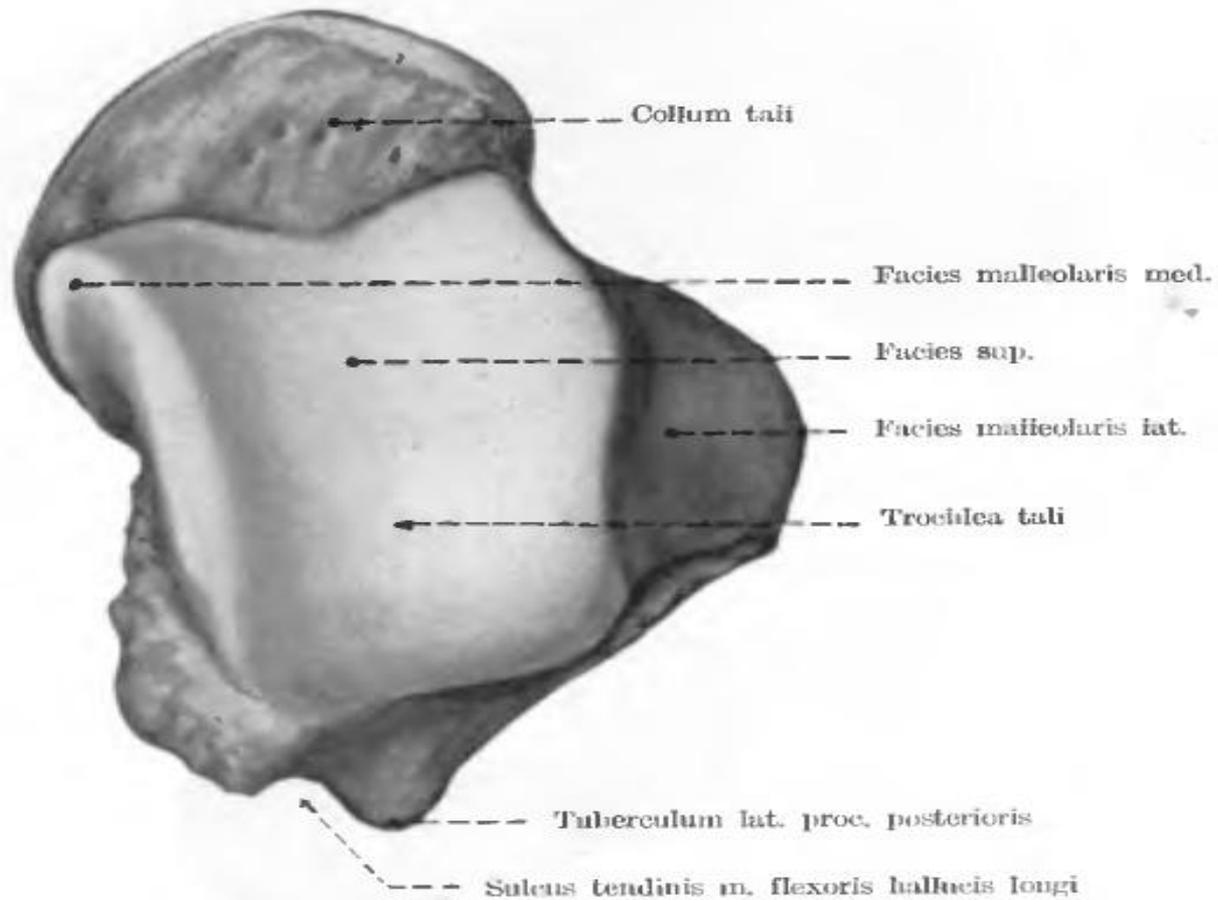

таллус



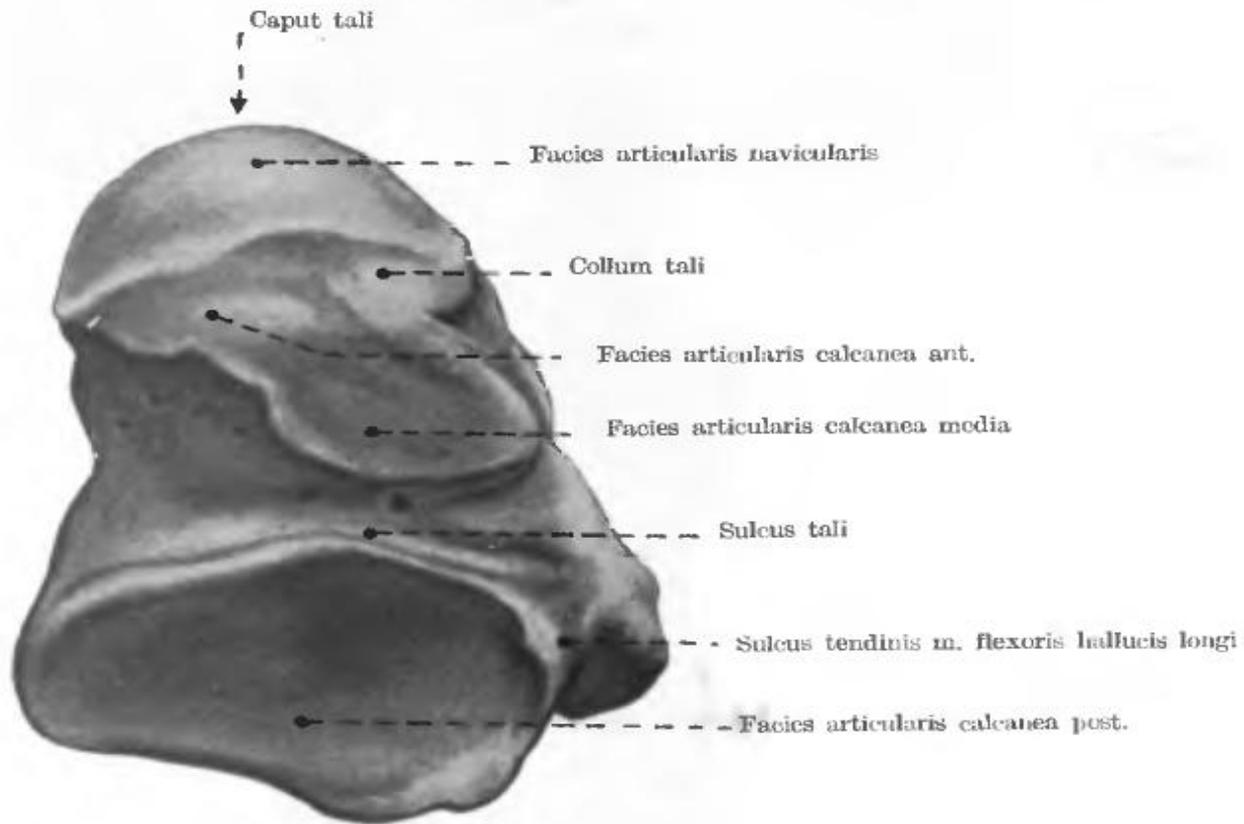

калкаринус





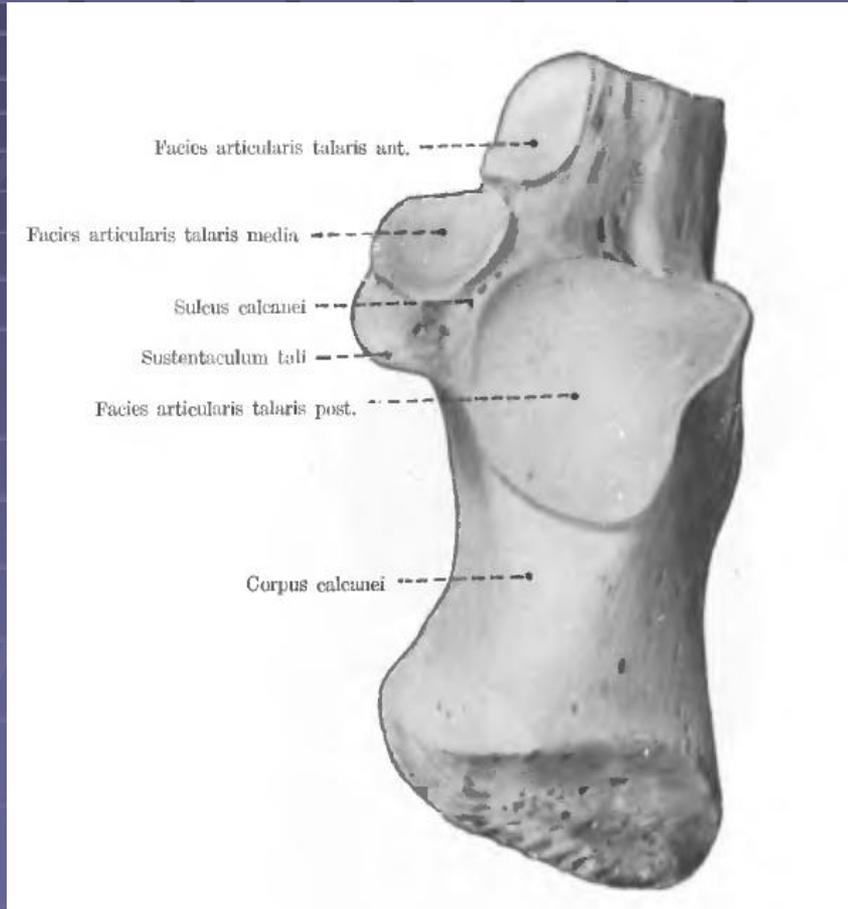

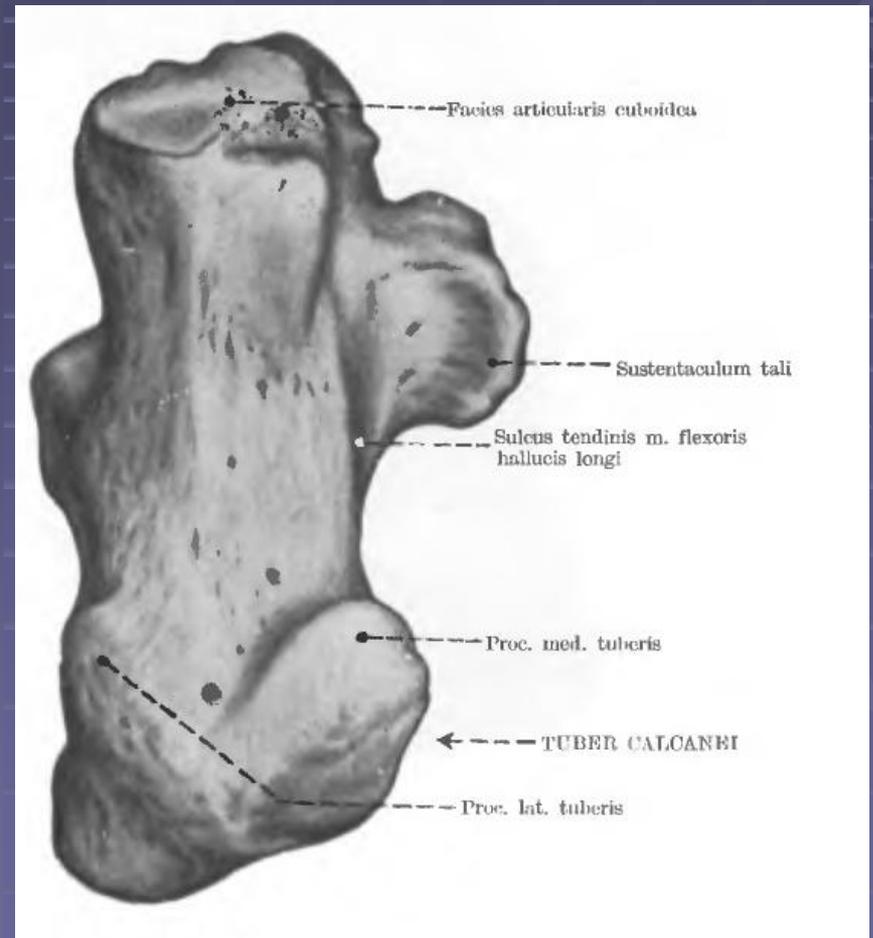

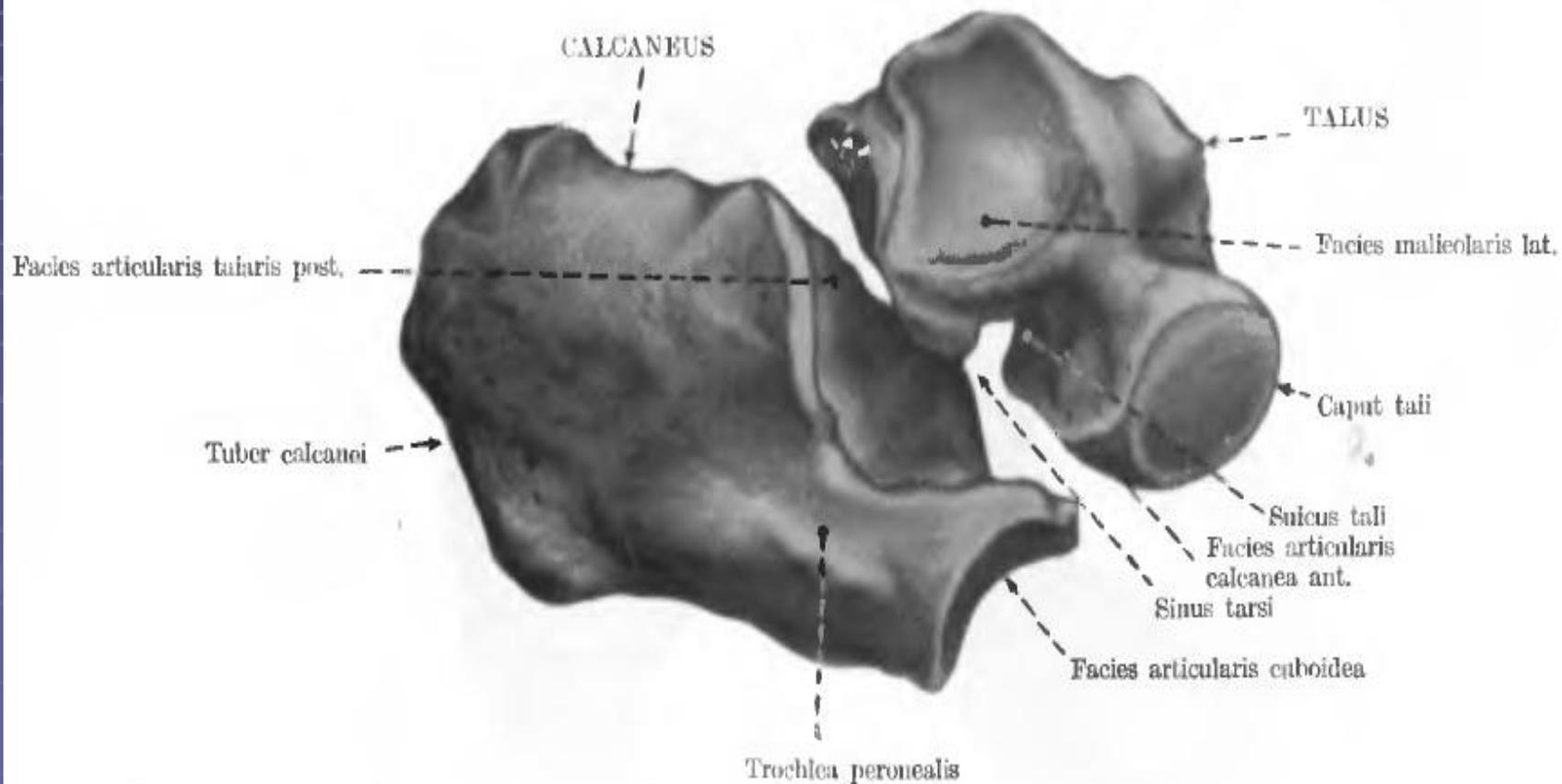

Кубовидная кость

